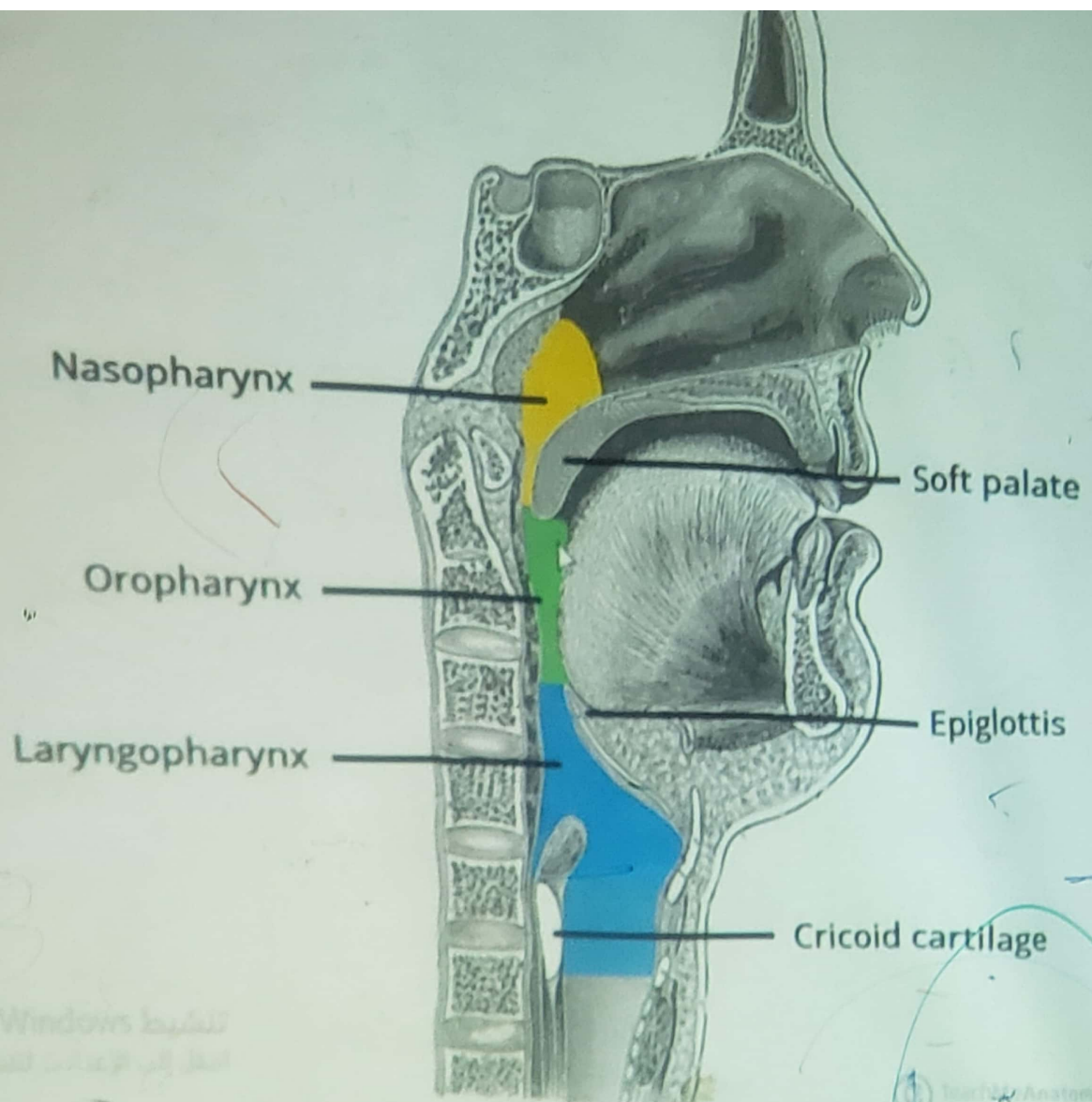
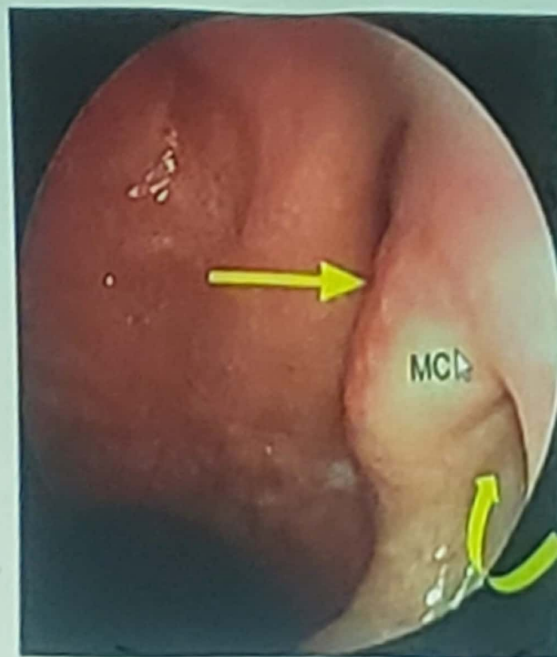
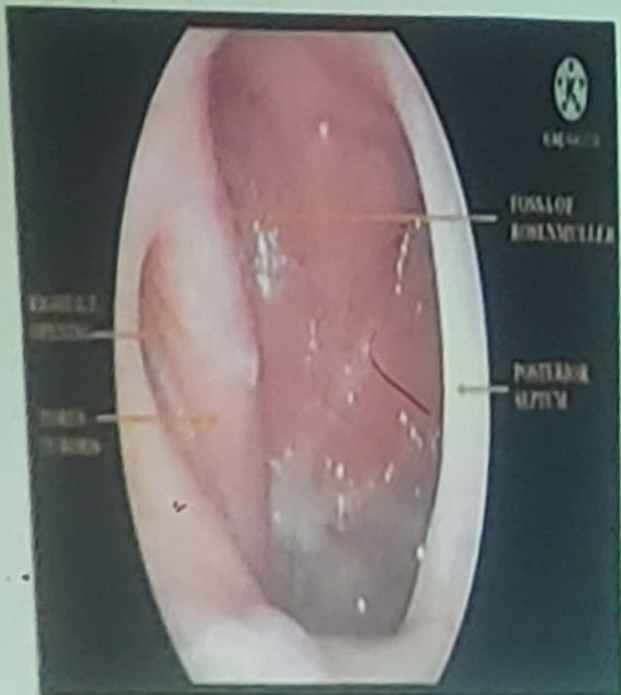




Adenoids Facies

- Sunken eyes
- Narrow pinched nostrils
- Open mouth
- High-arched palate
- Crowded teeth
- Dull mask-like face
- Protruding teeth
- Drooling saliva
- Everted upper lip
- Rhinorrhoea
- Loss of nasolabial fold

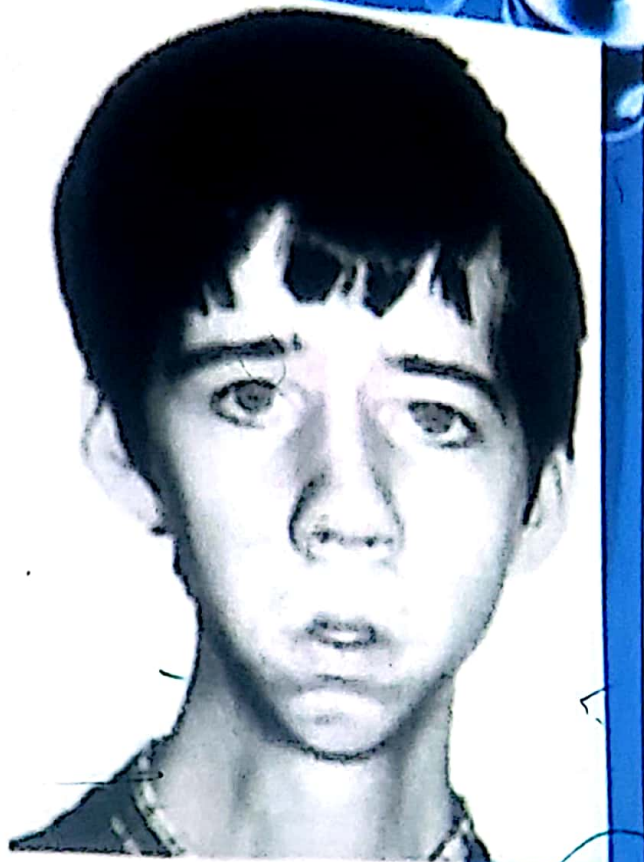

(a)



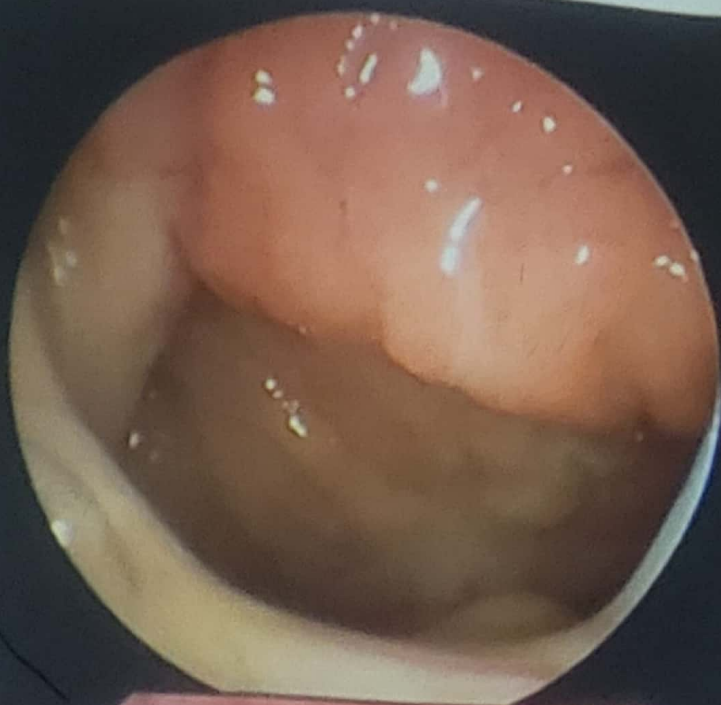

(b)

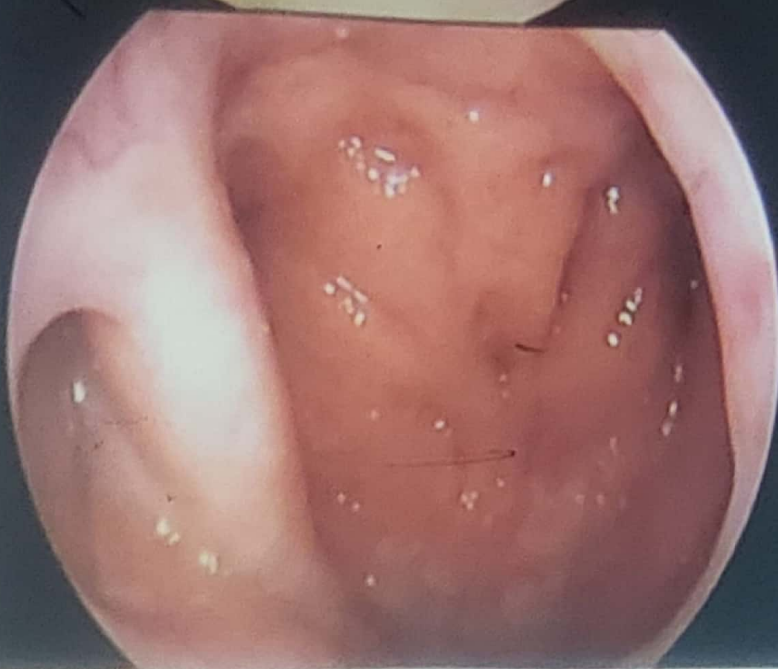

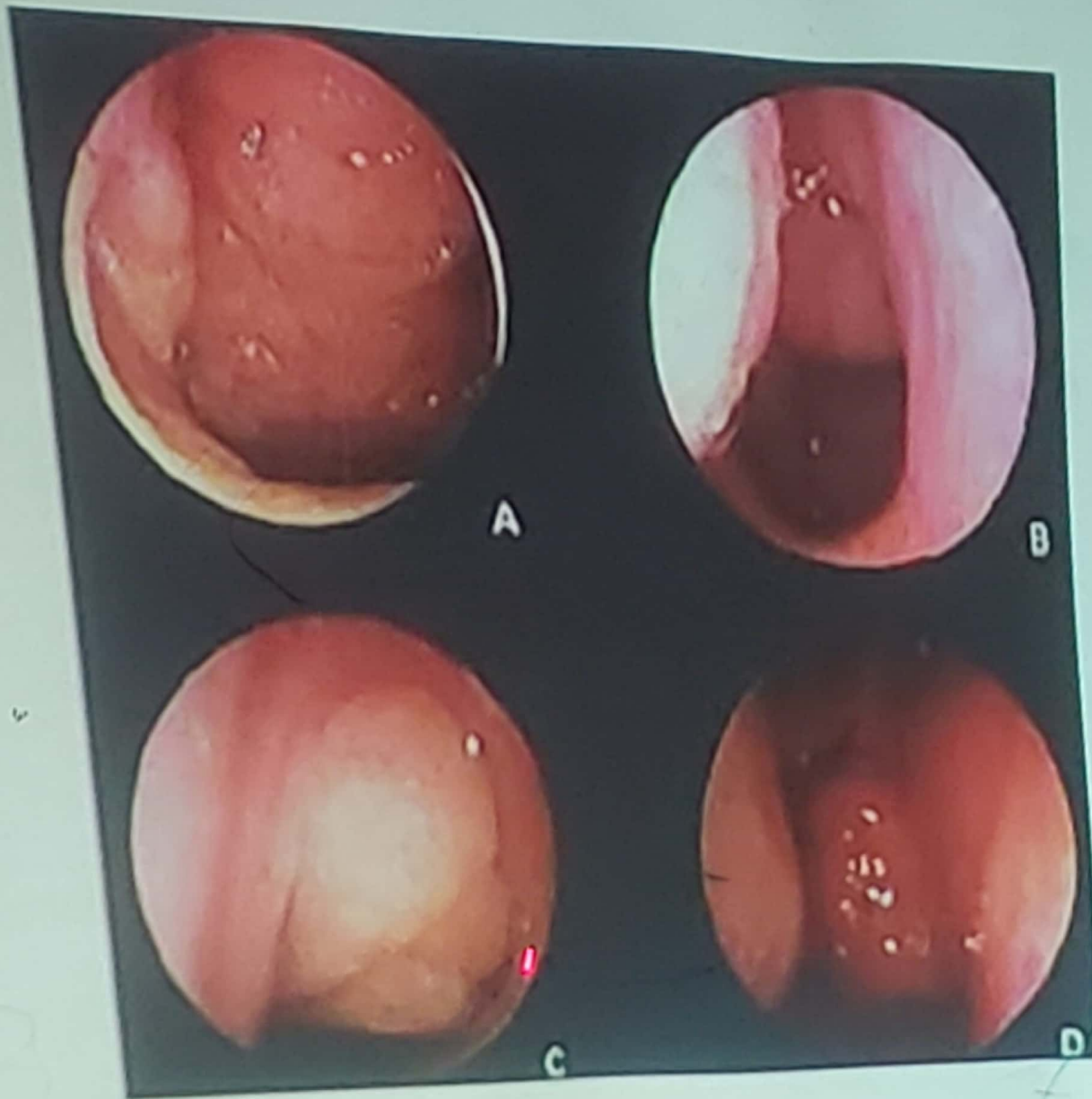

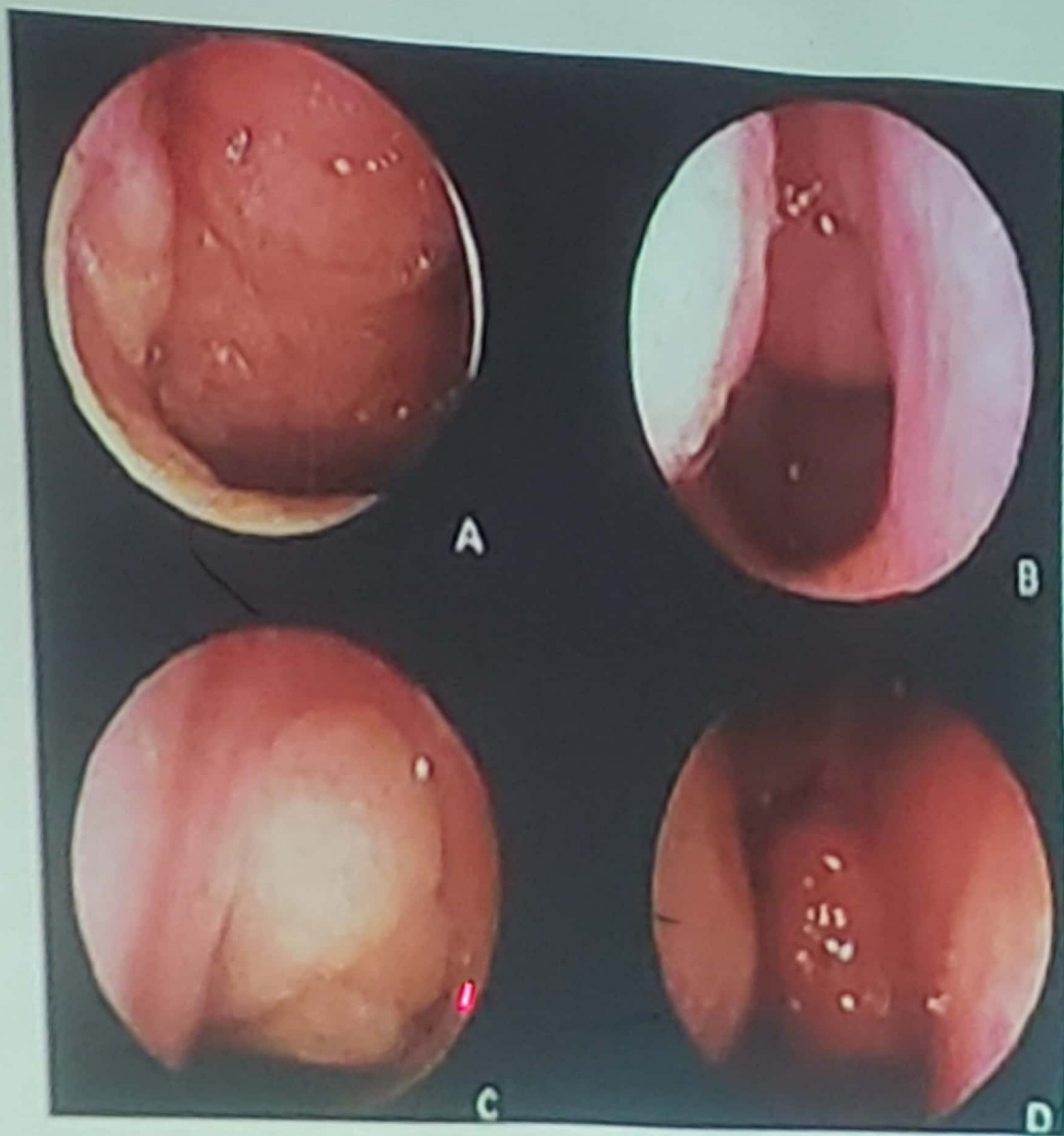

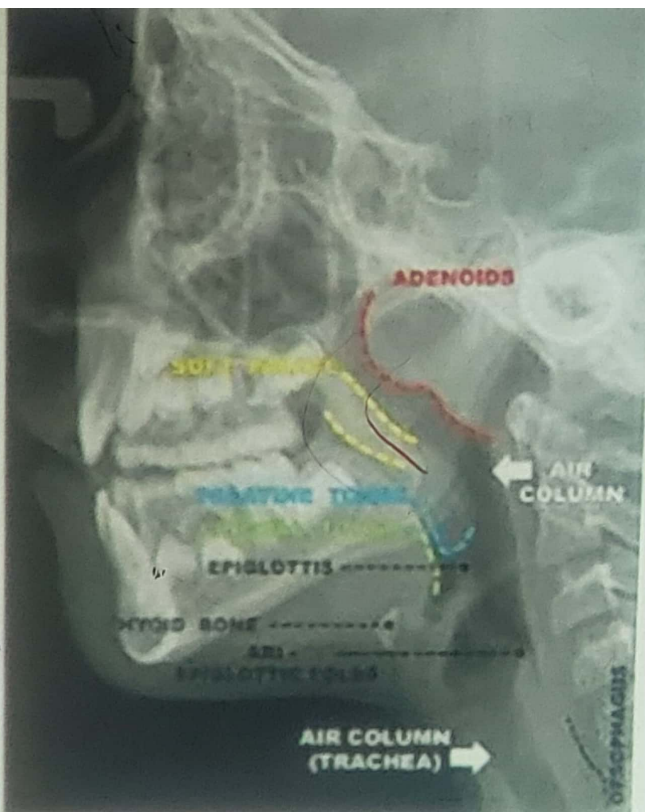

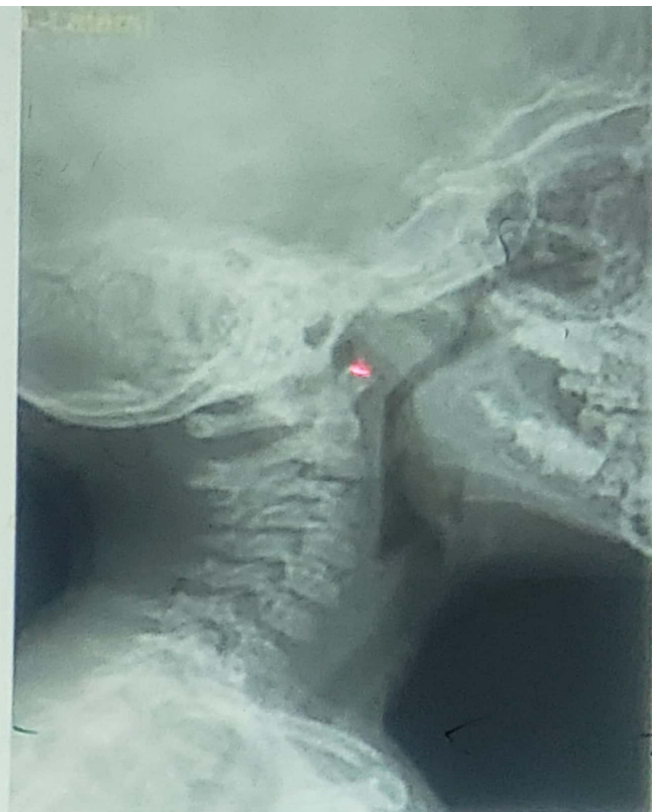

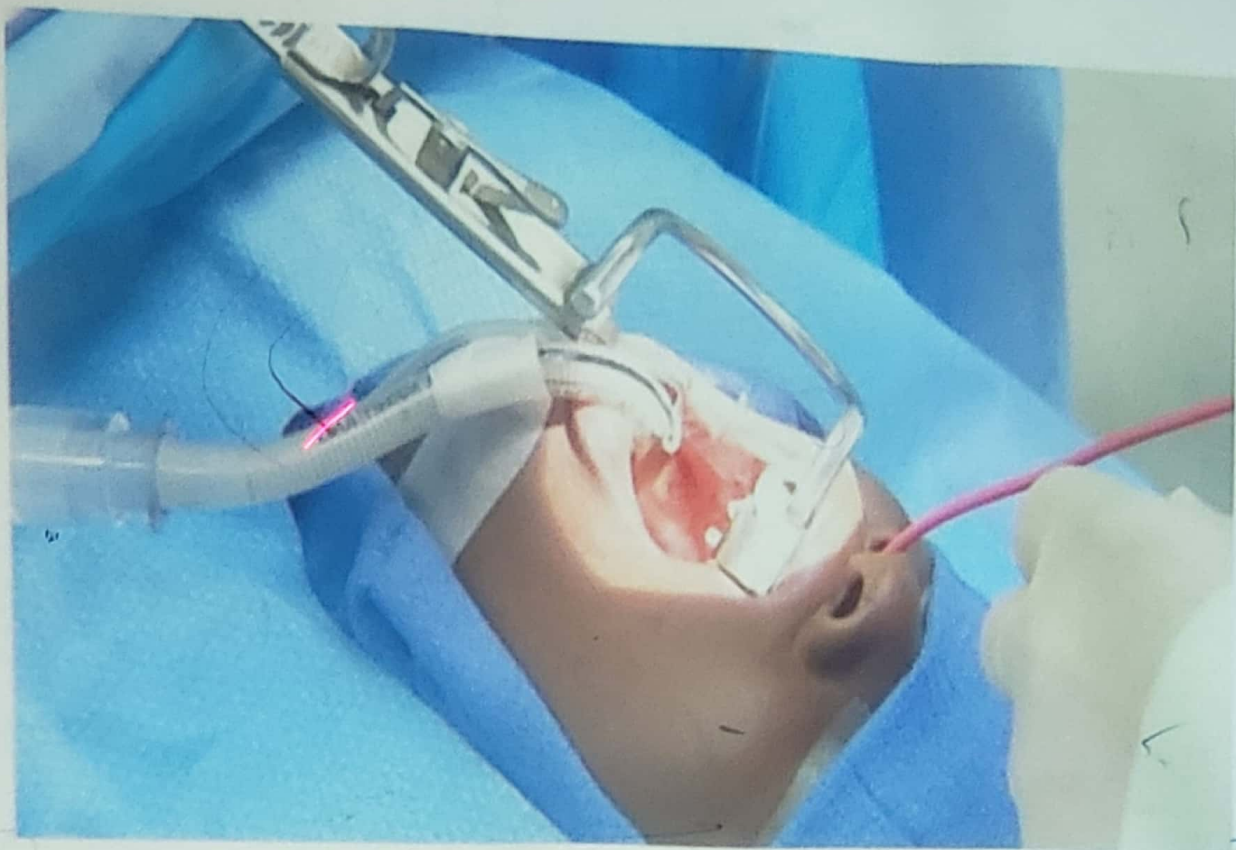

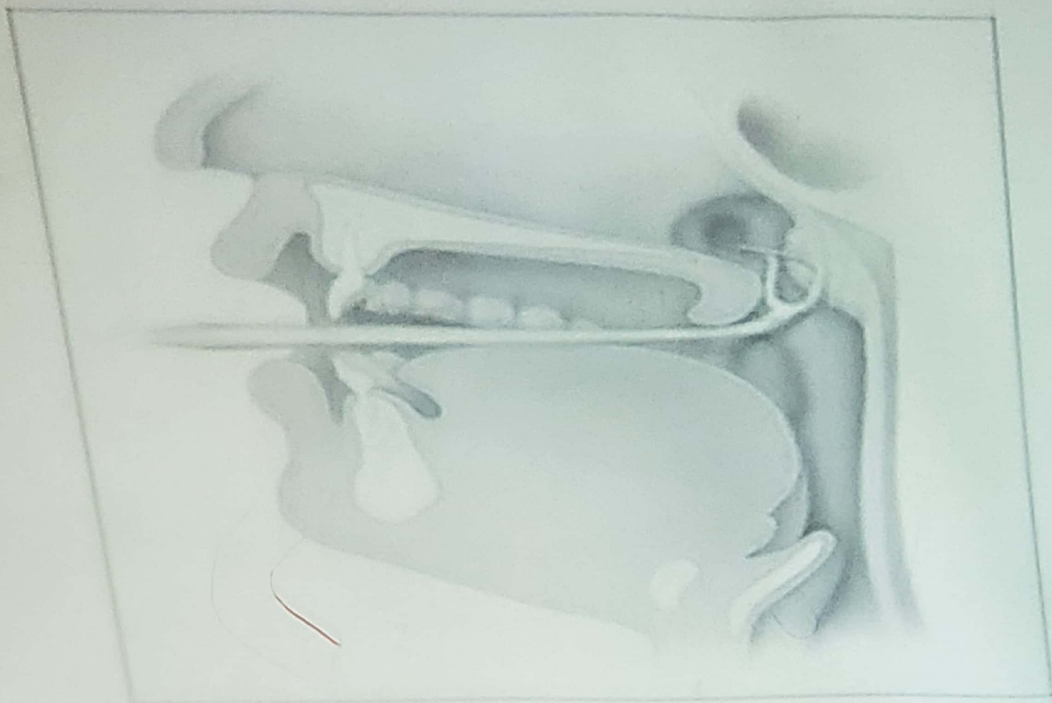

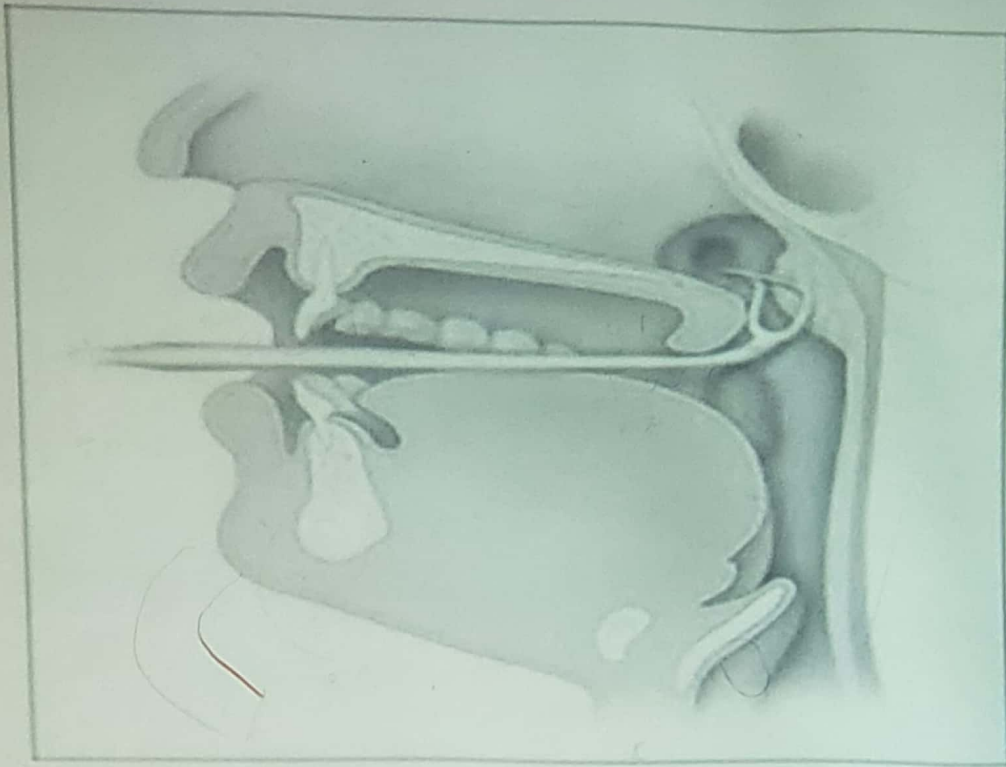

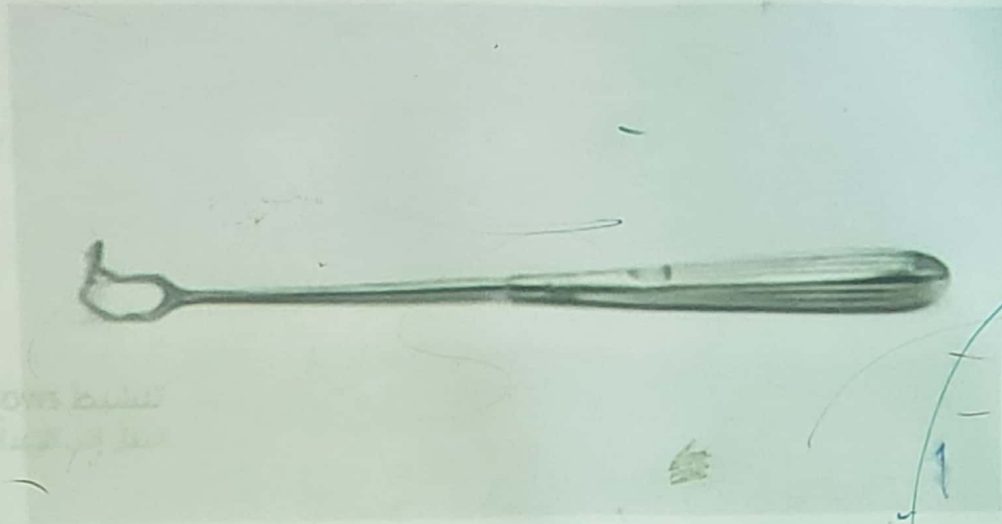

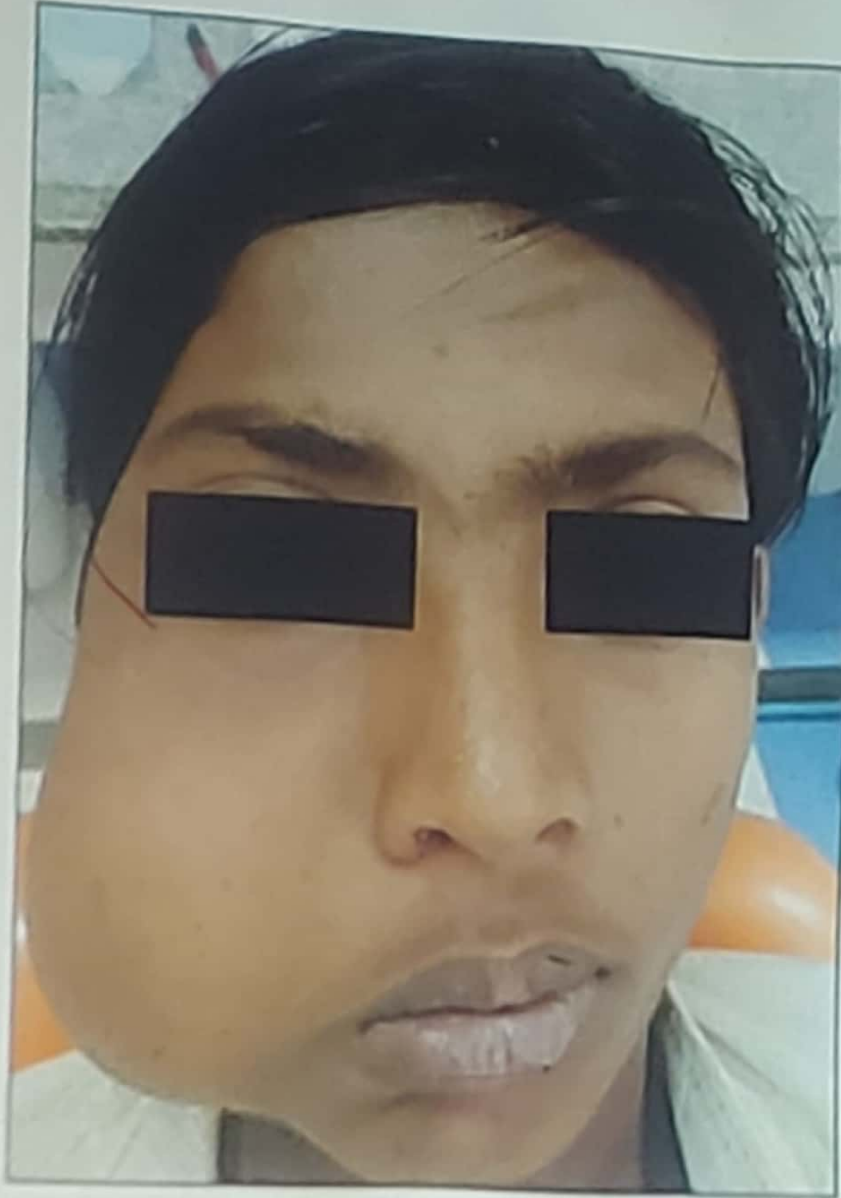

Extraoral photograph of the patient showing

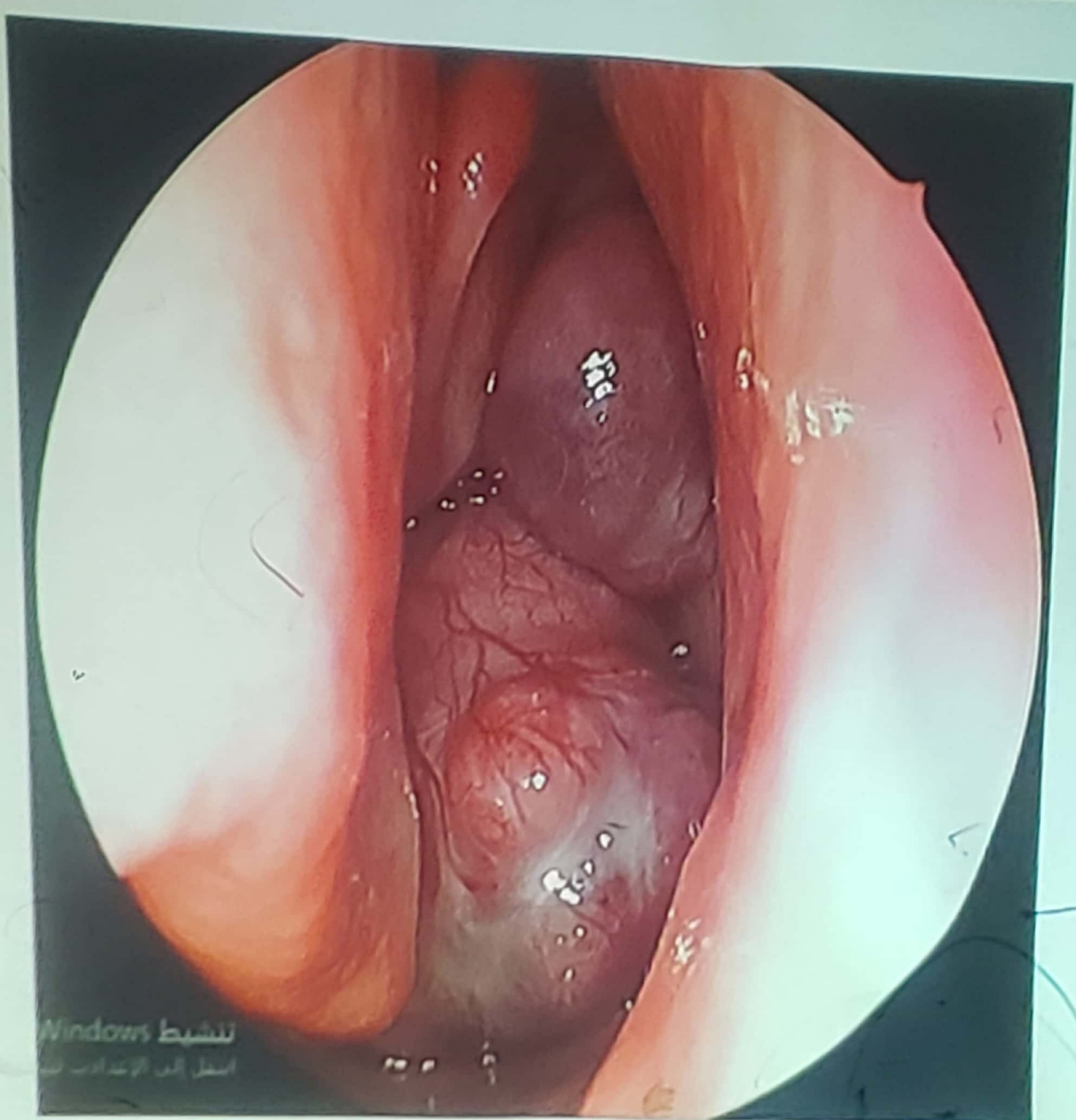

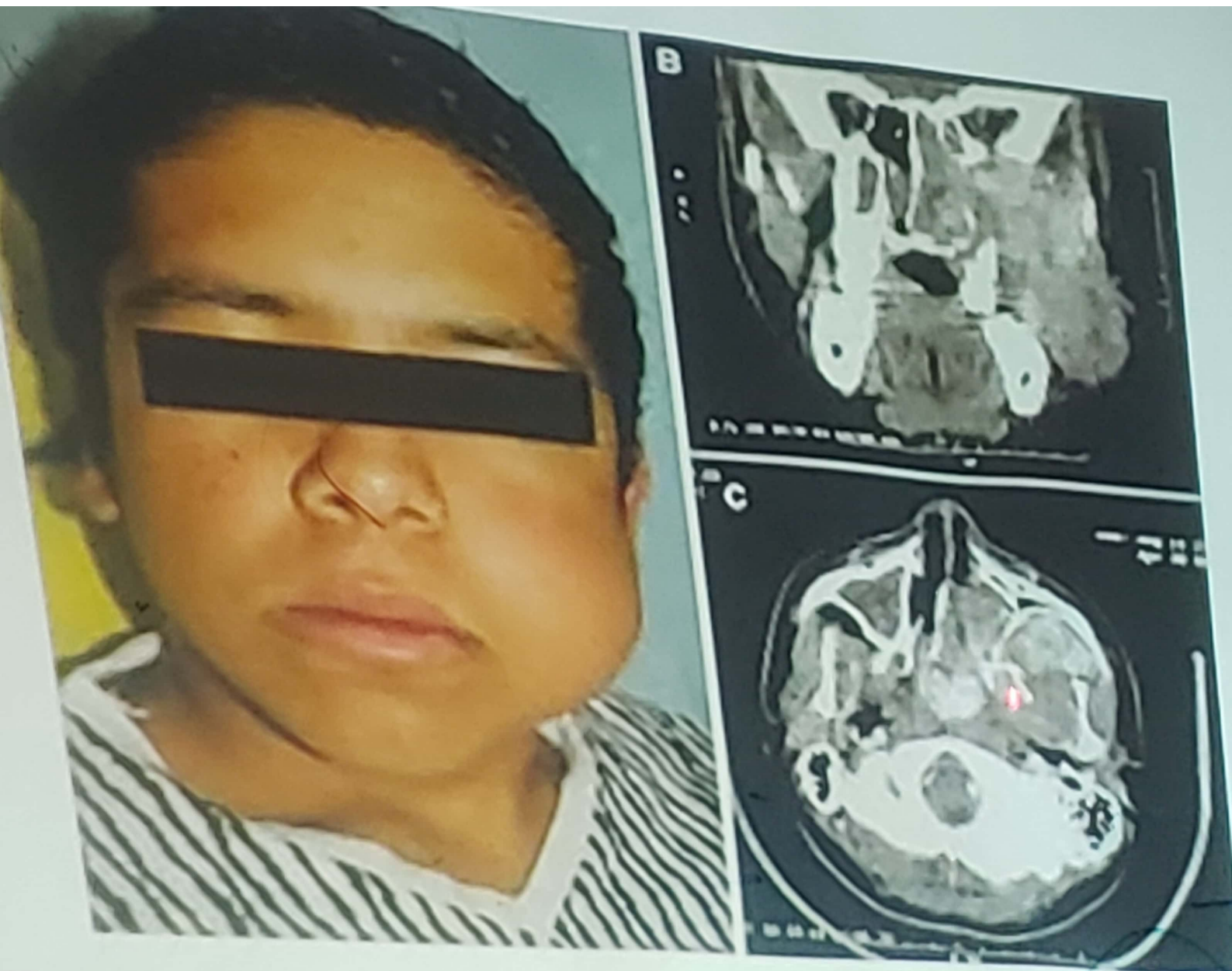

60 years old
nasal obst.
Unilateral SOM
neck swelling

nasopharyngeal carcinoma





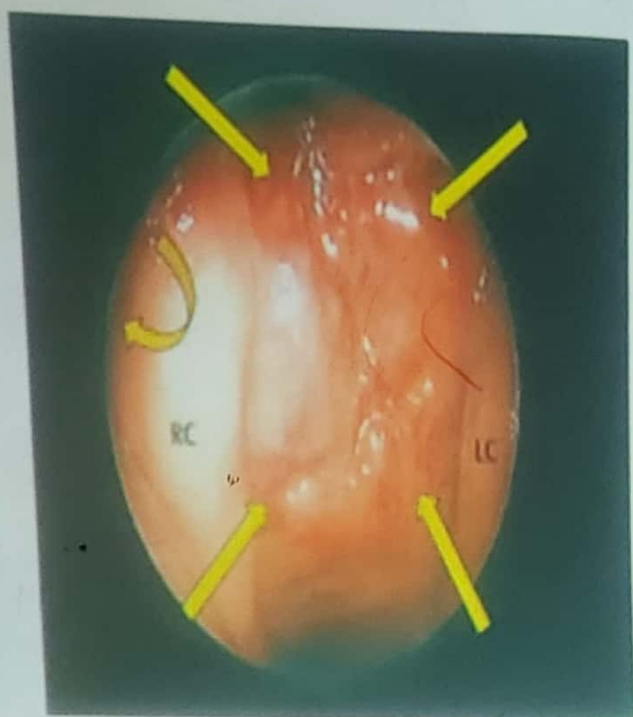

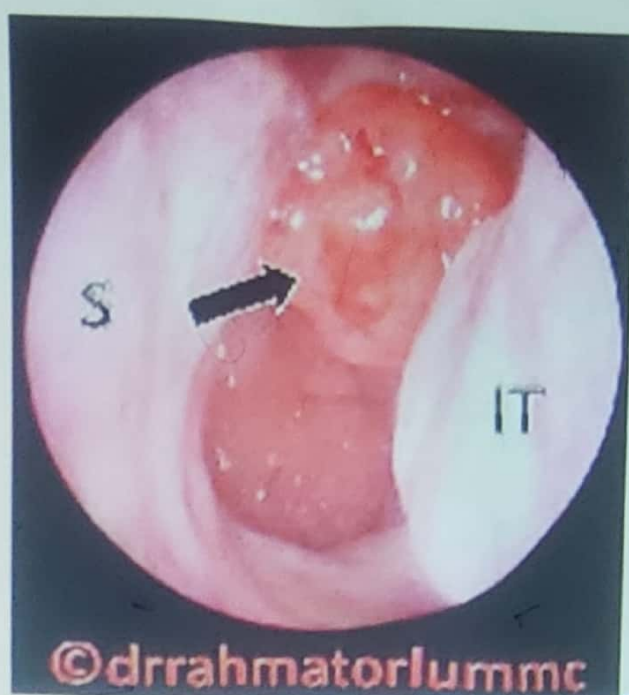

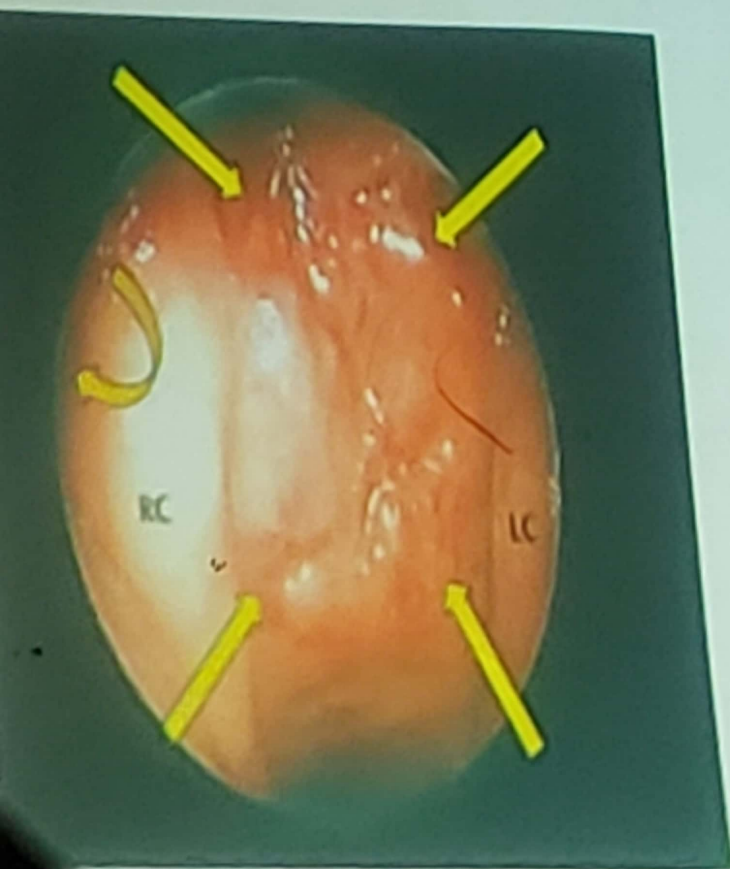

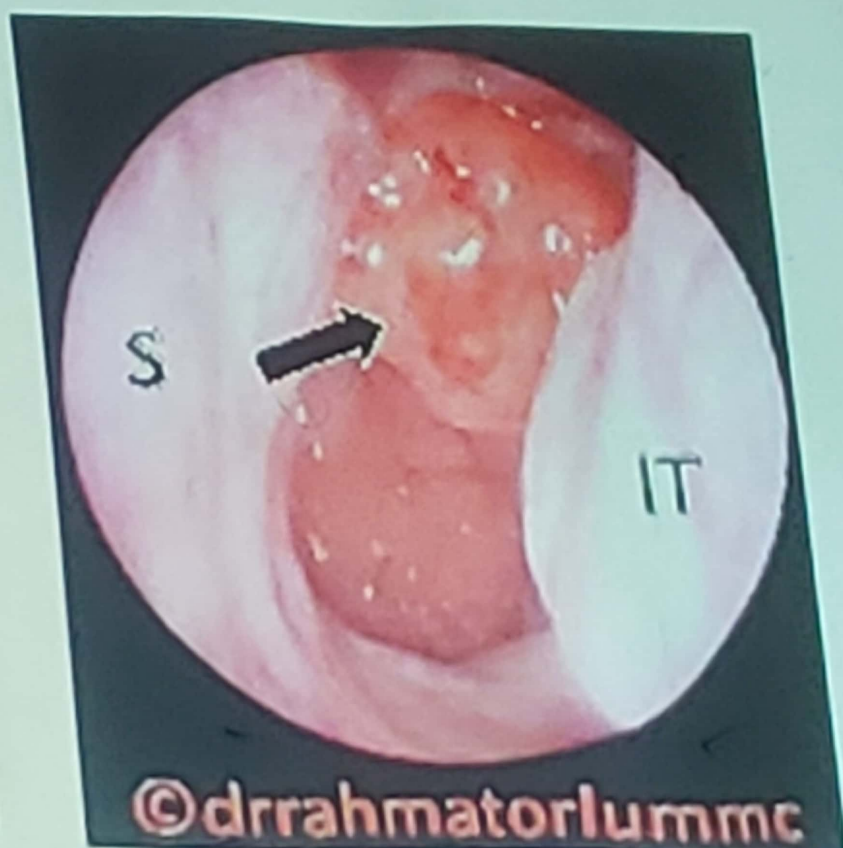

Symptoms of oropharyngeal diseases:

Dysphagia

Hot potato voice

Halitosis

Referred pain

Regurgitation of food & fluid

What Do You Mean
My Baby's
"Tongue-Tied?"

Health & Parenting

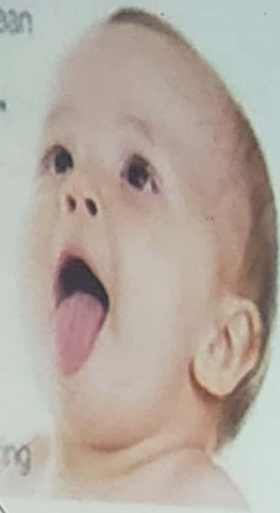

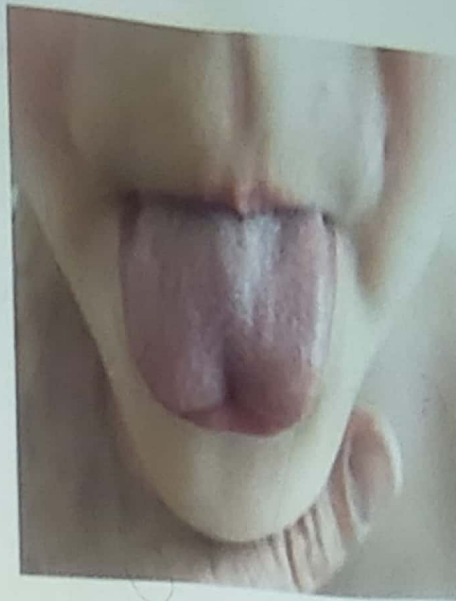

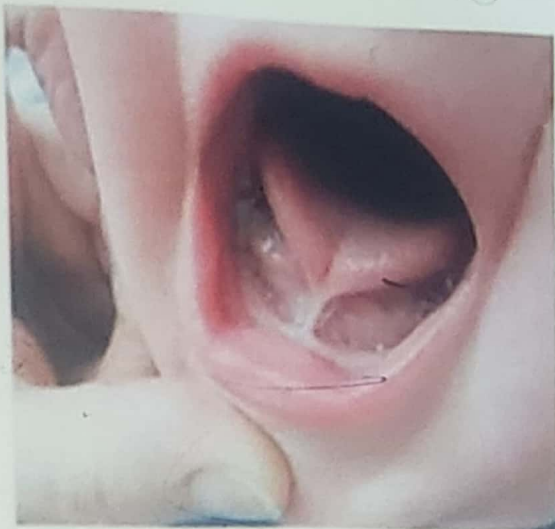

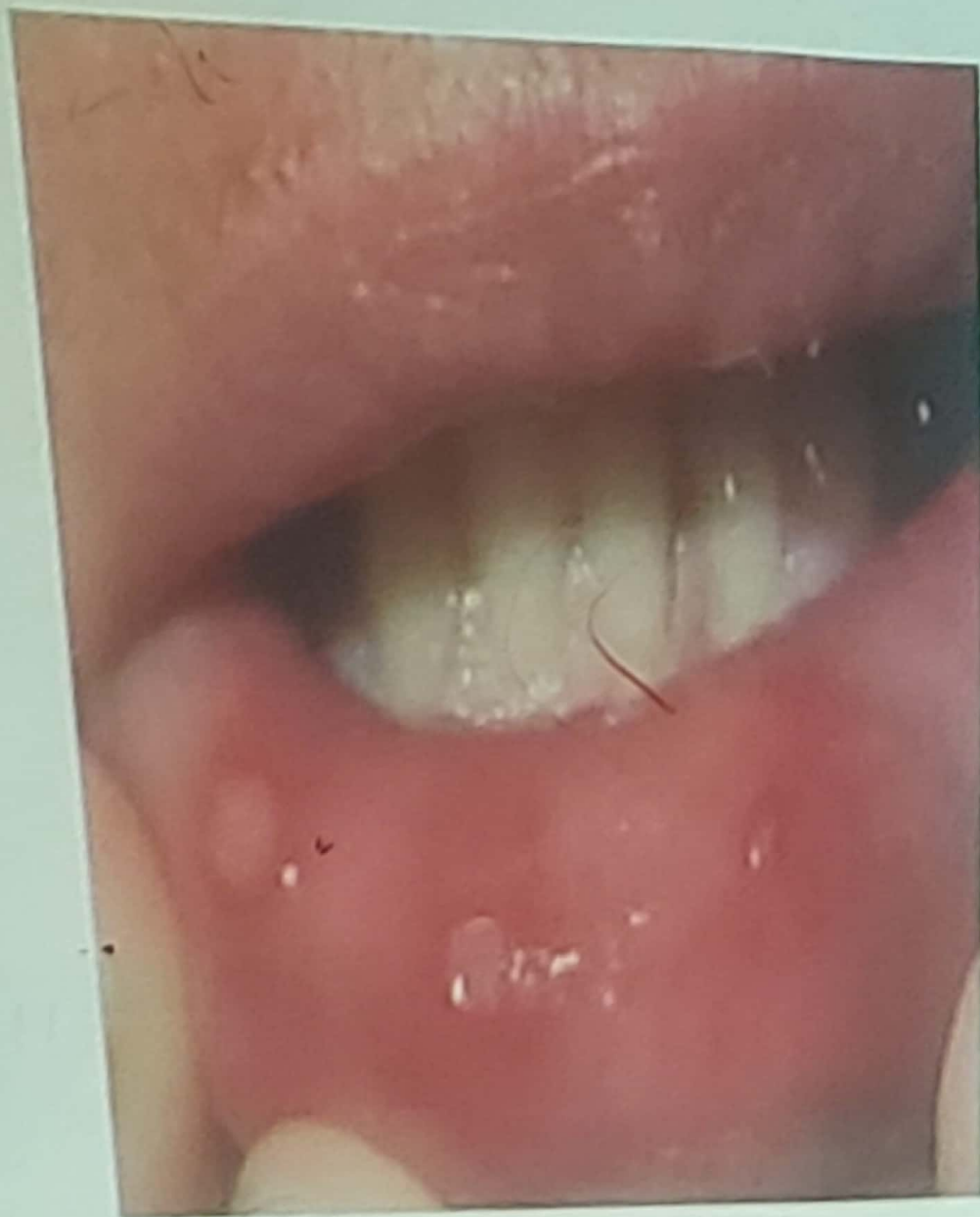

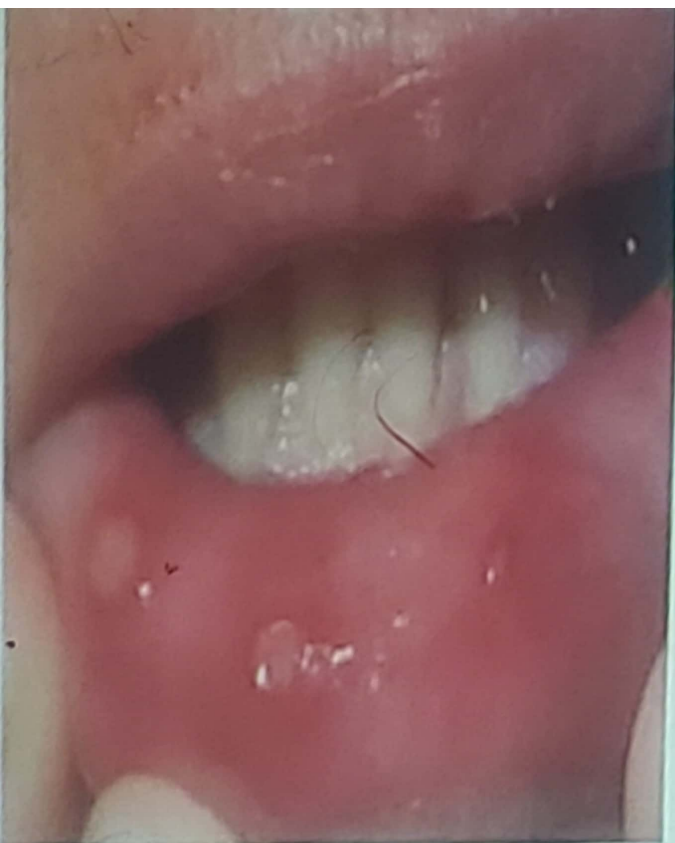

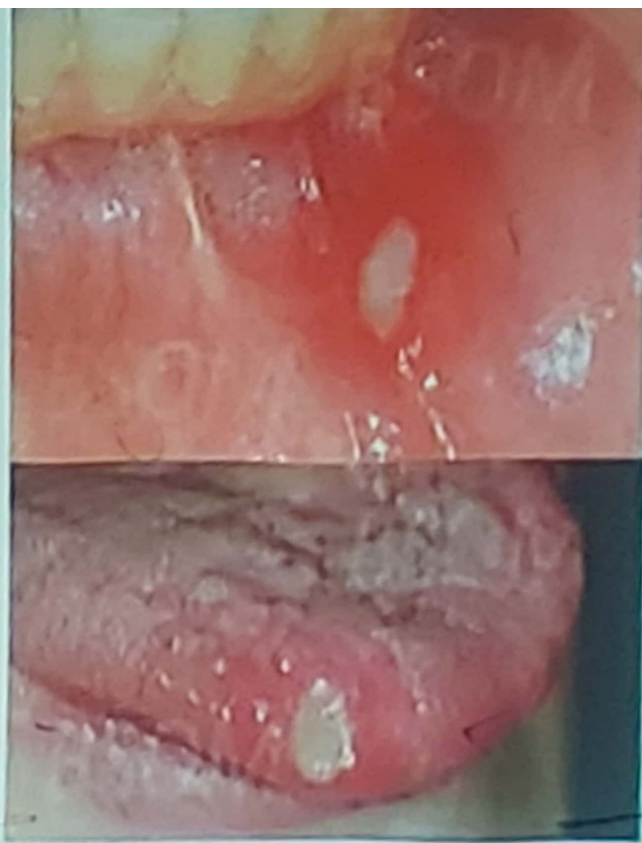

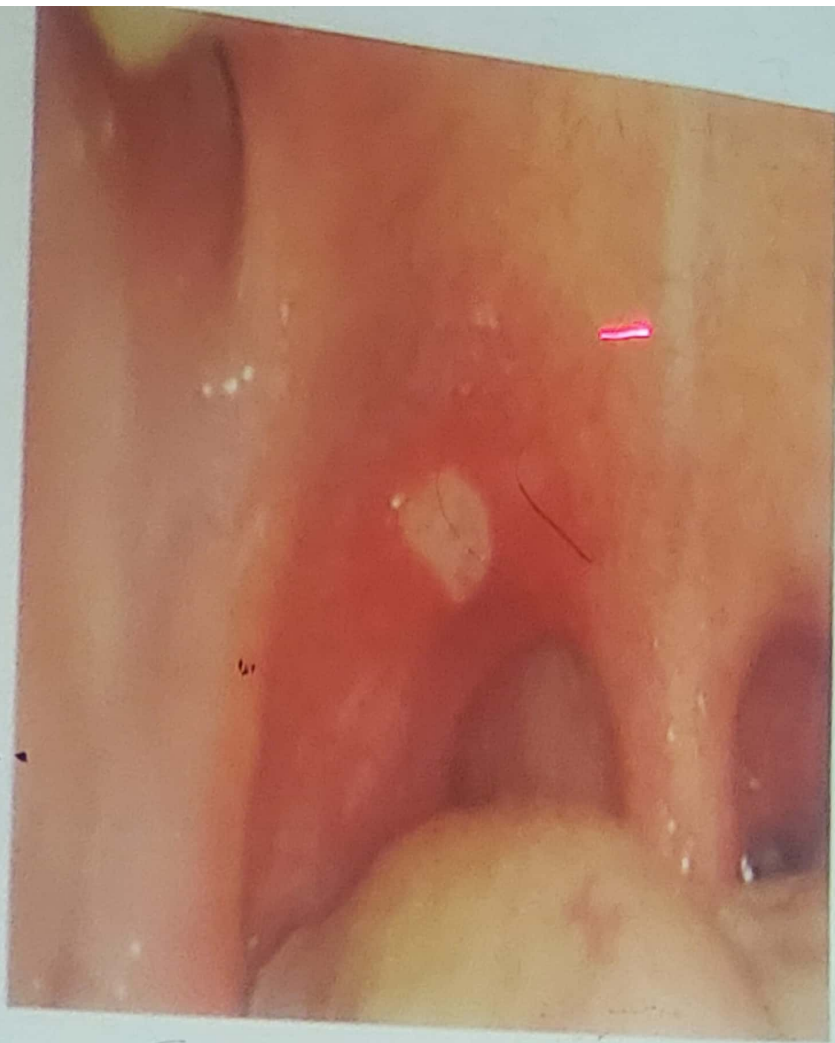

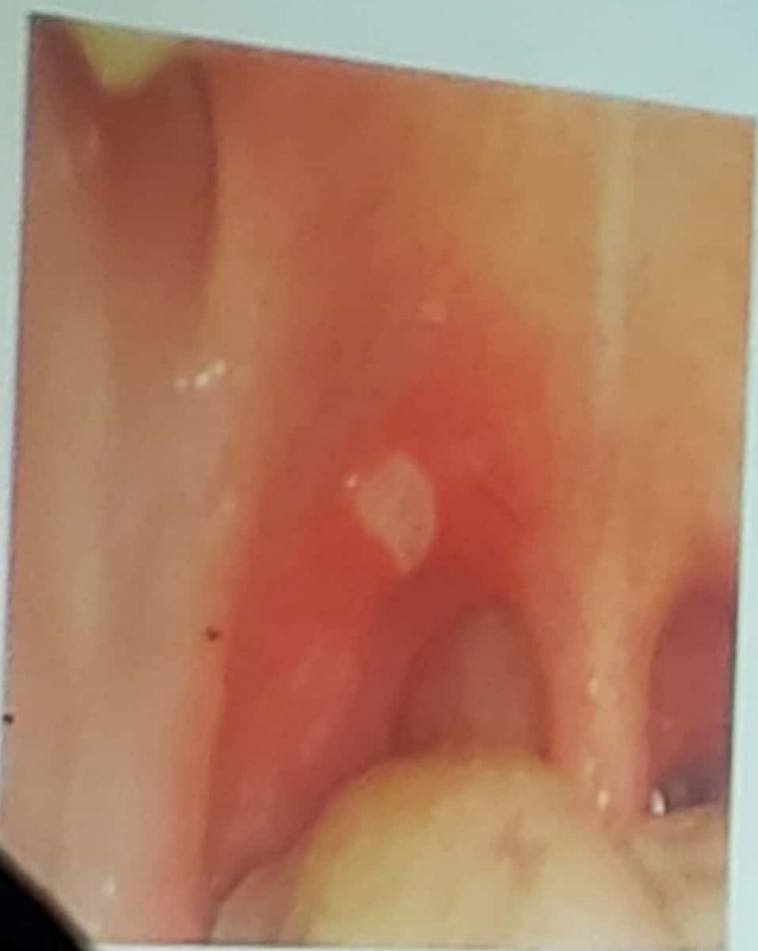

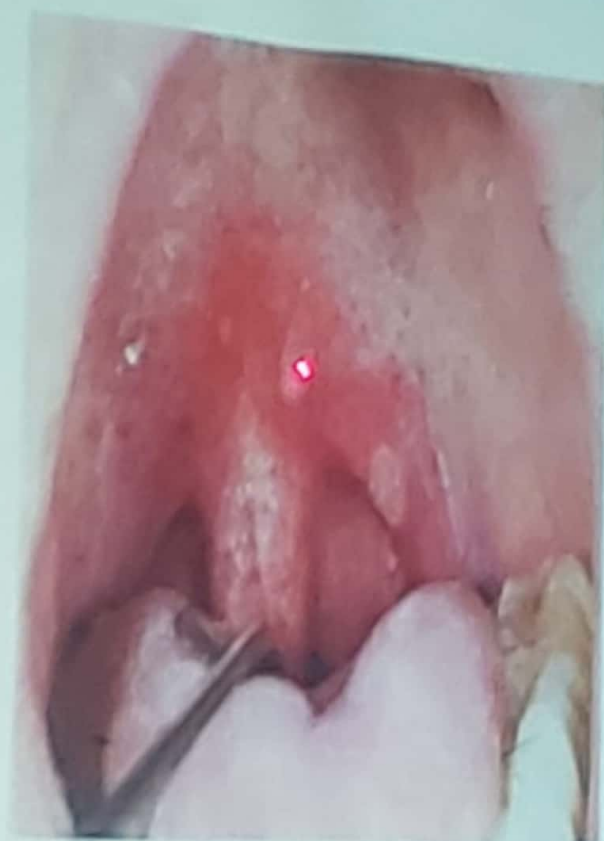

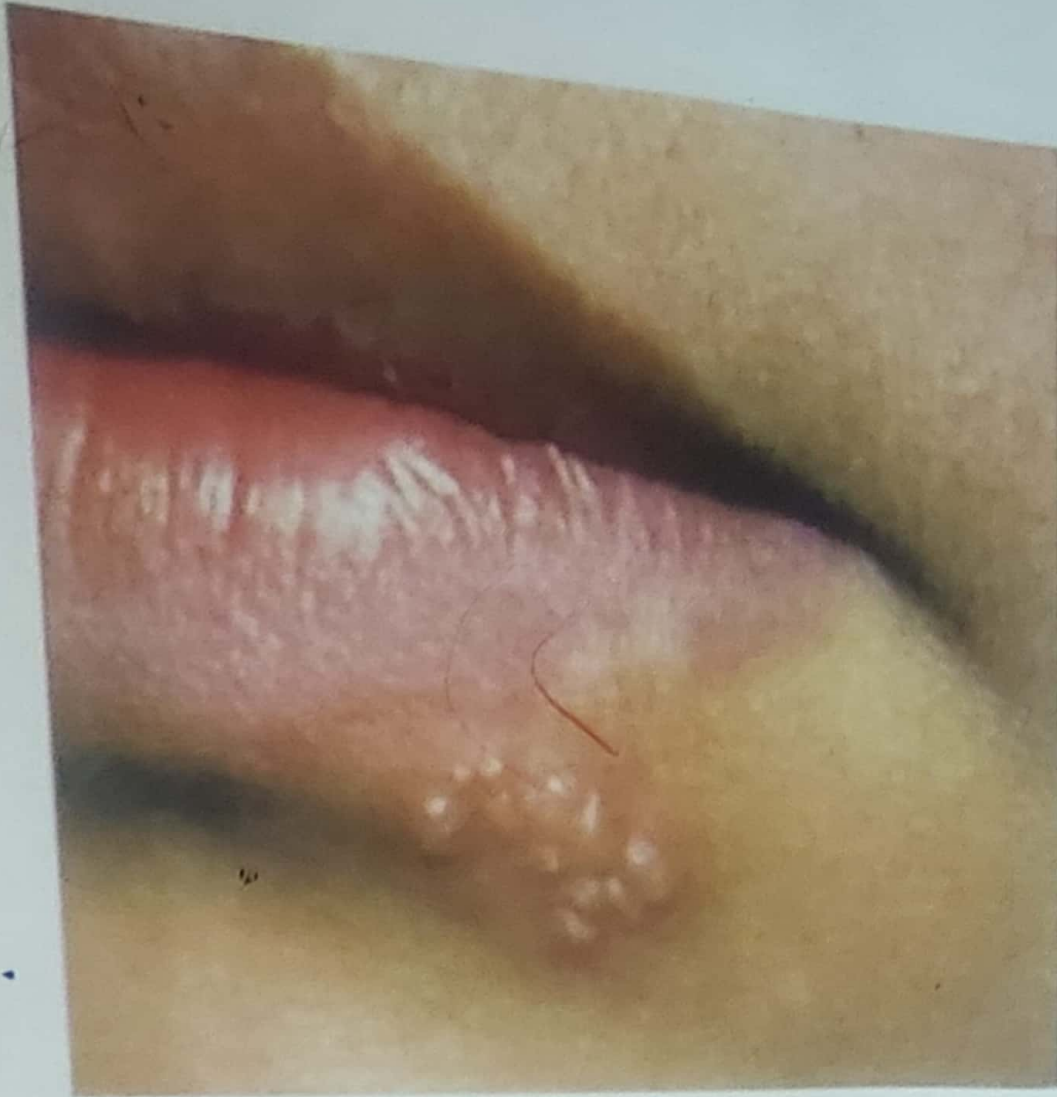

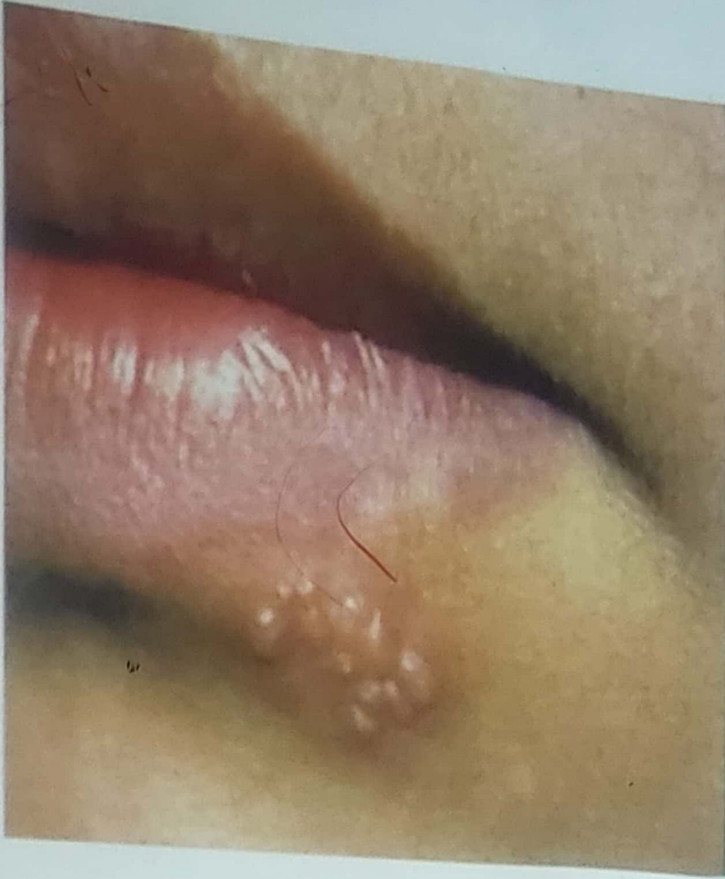

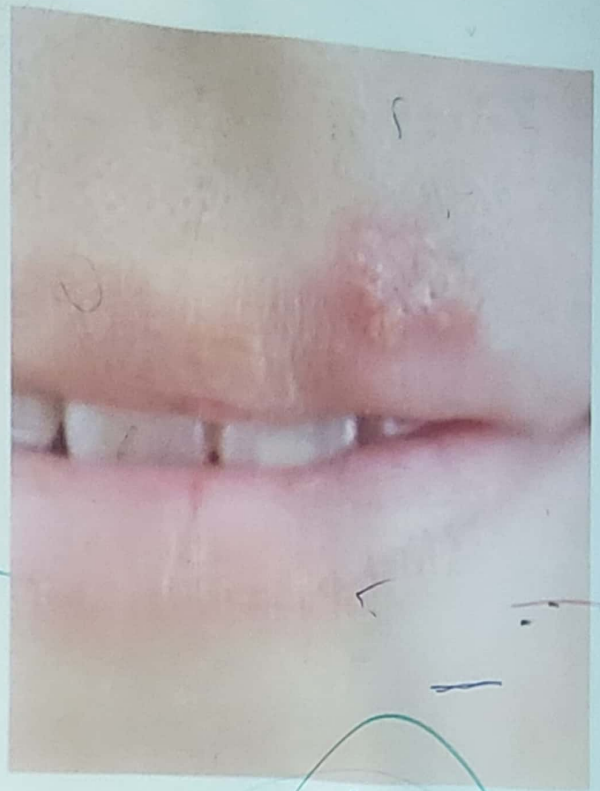

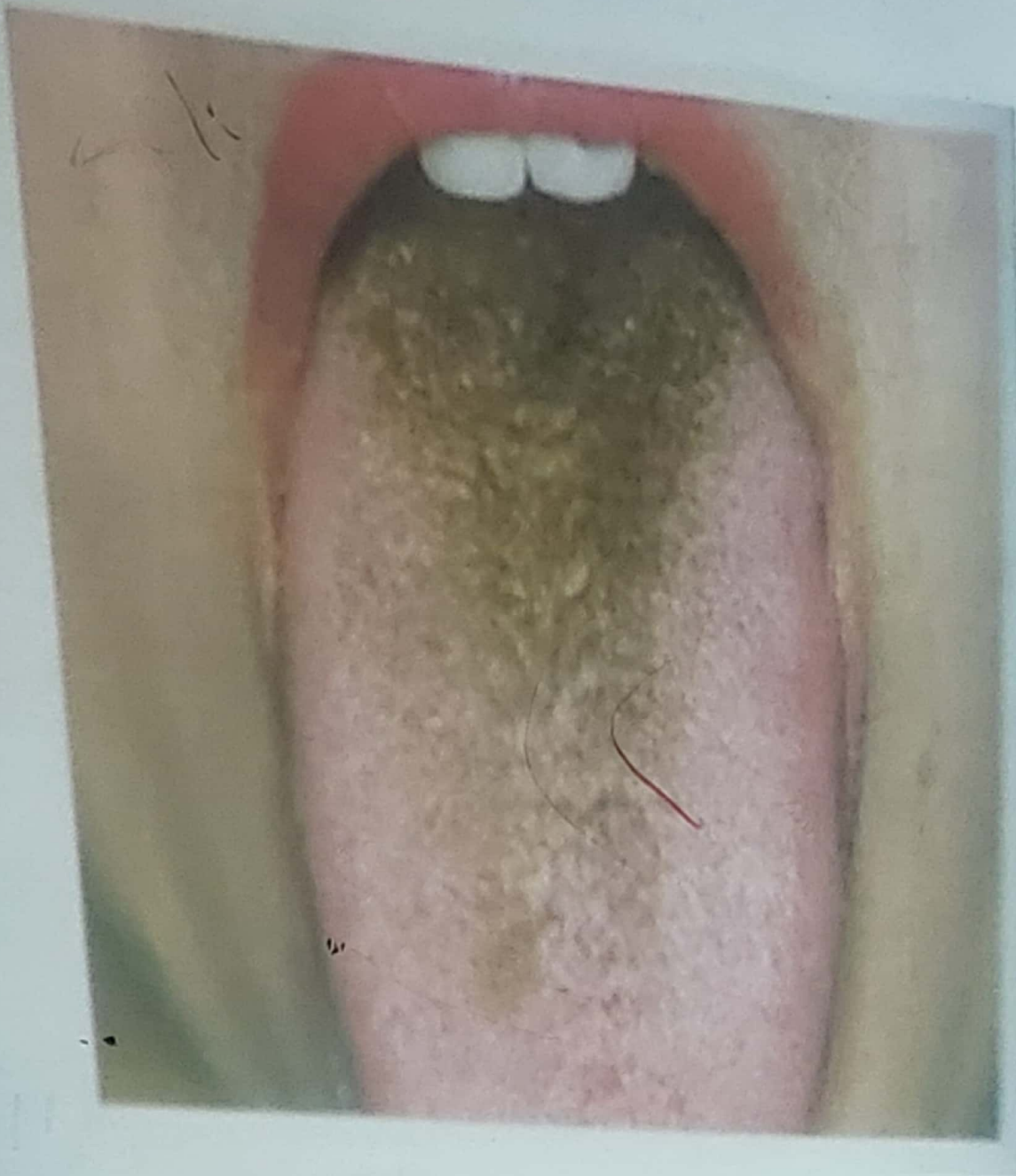

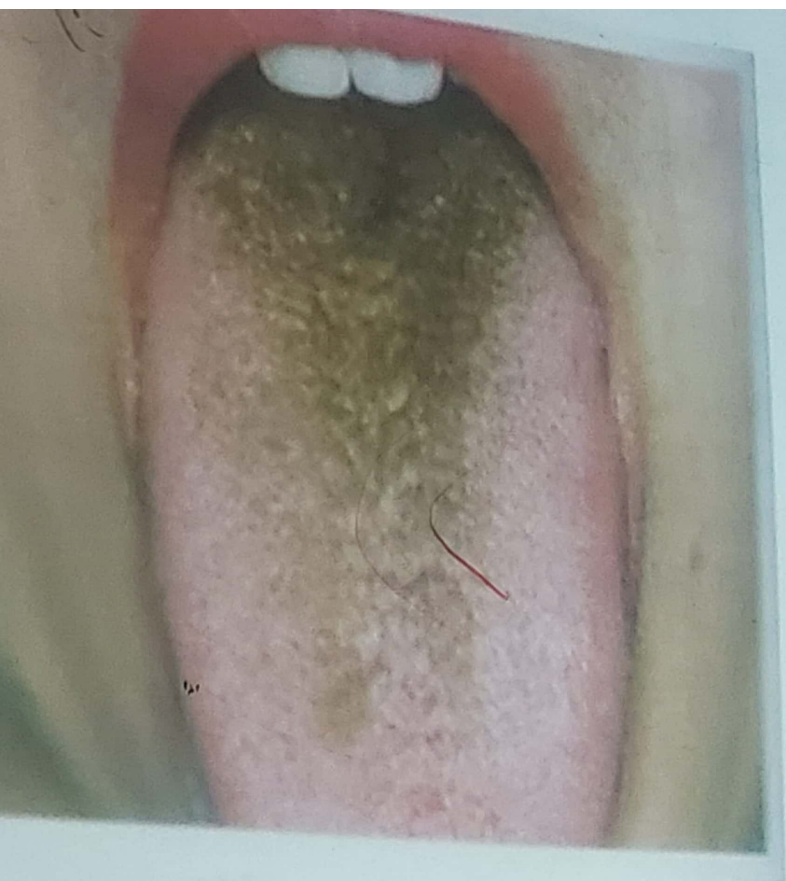

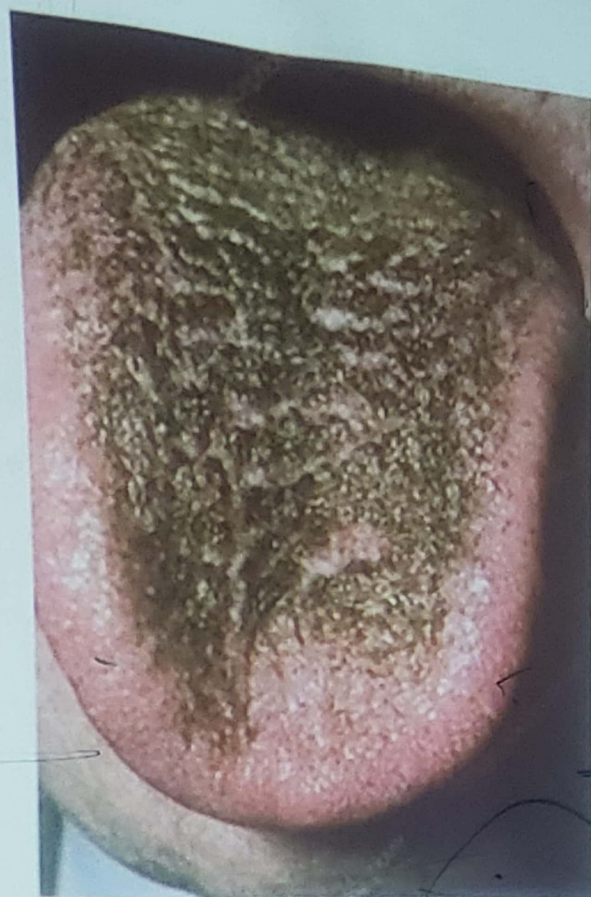

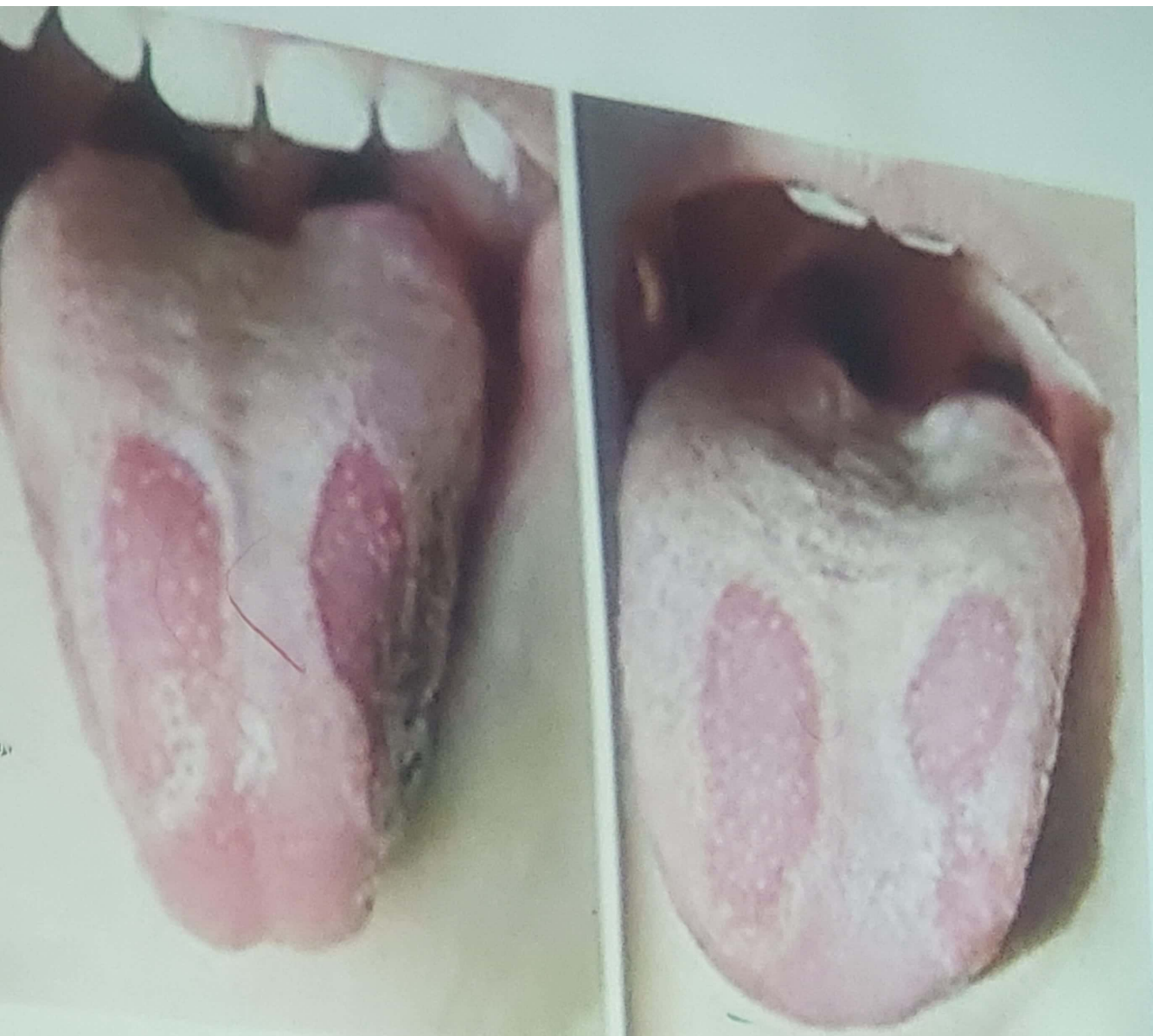

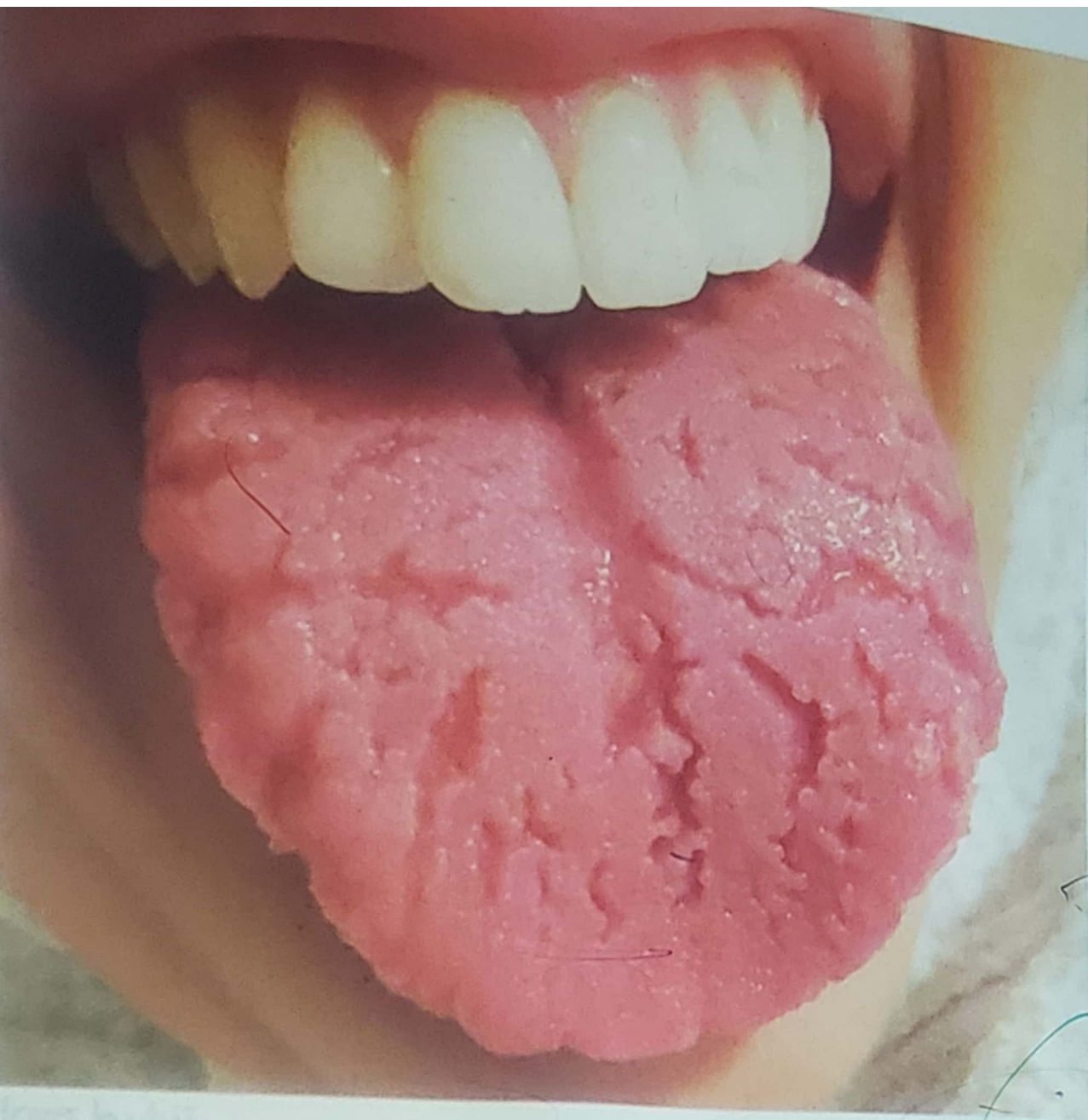

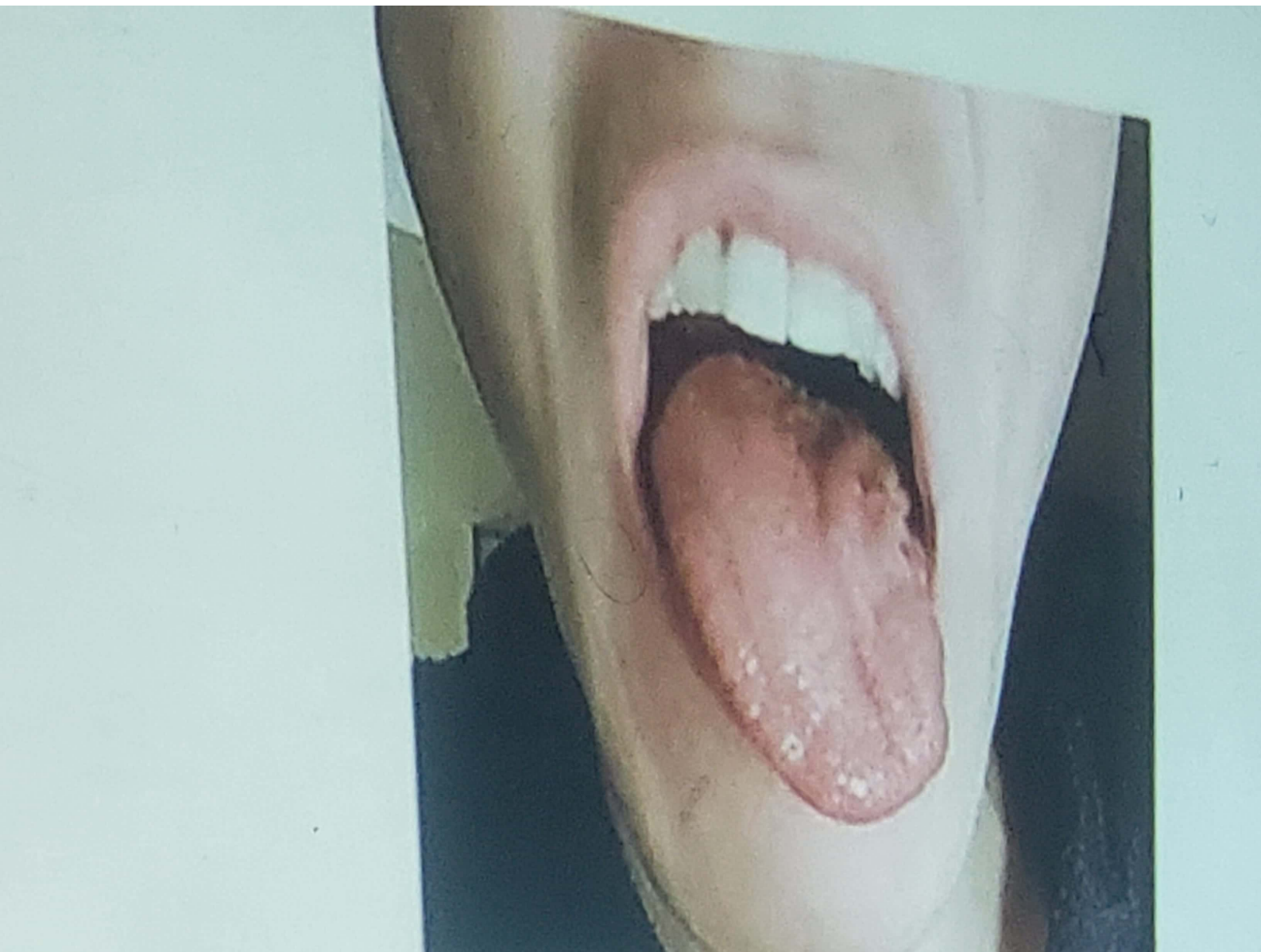

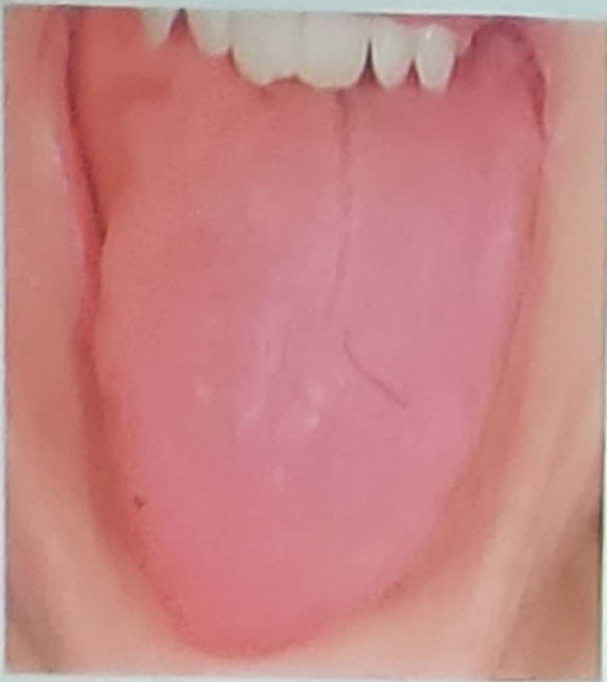

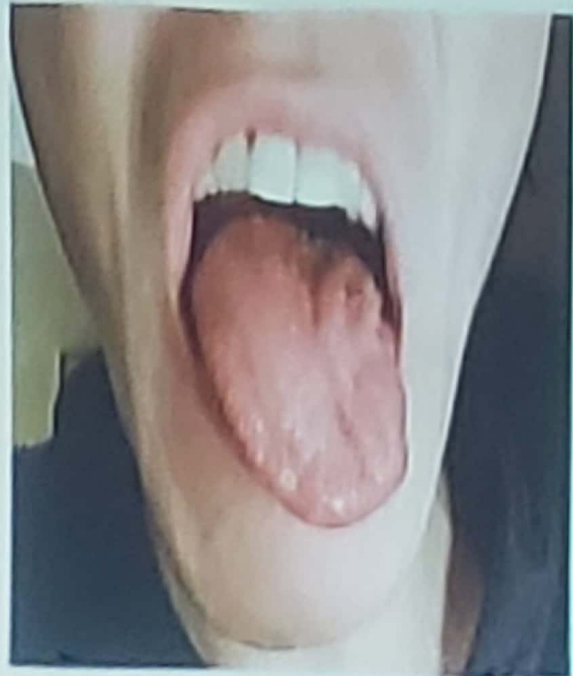

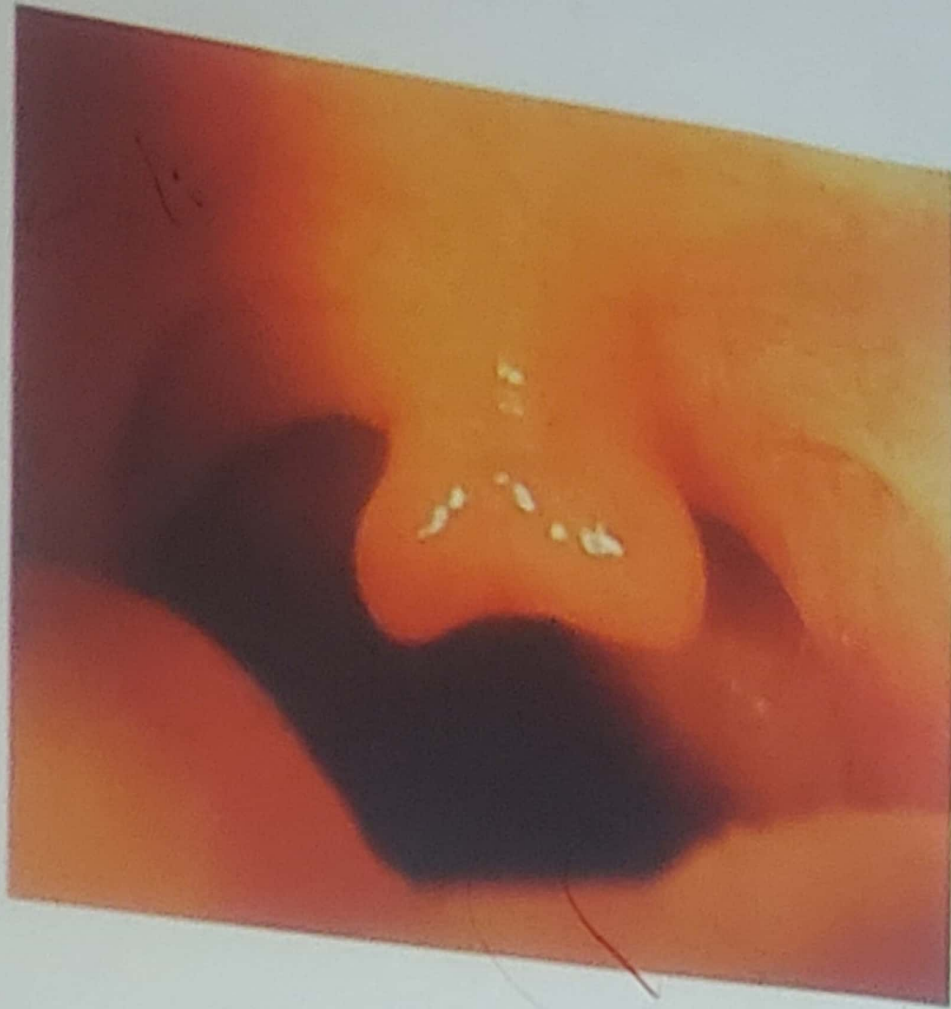

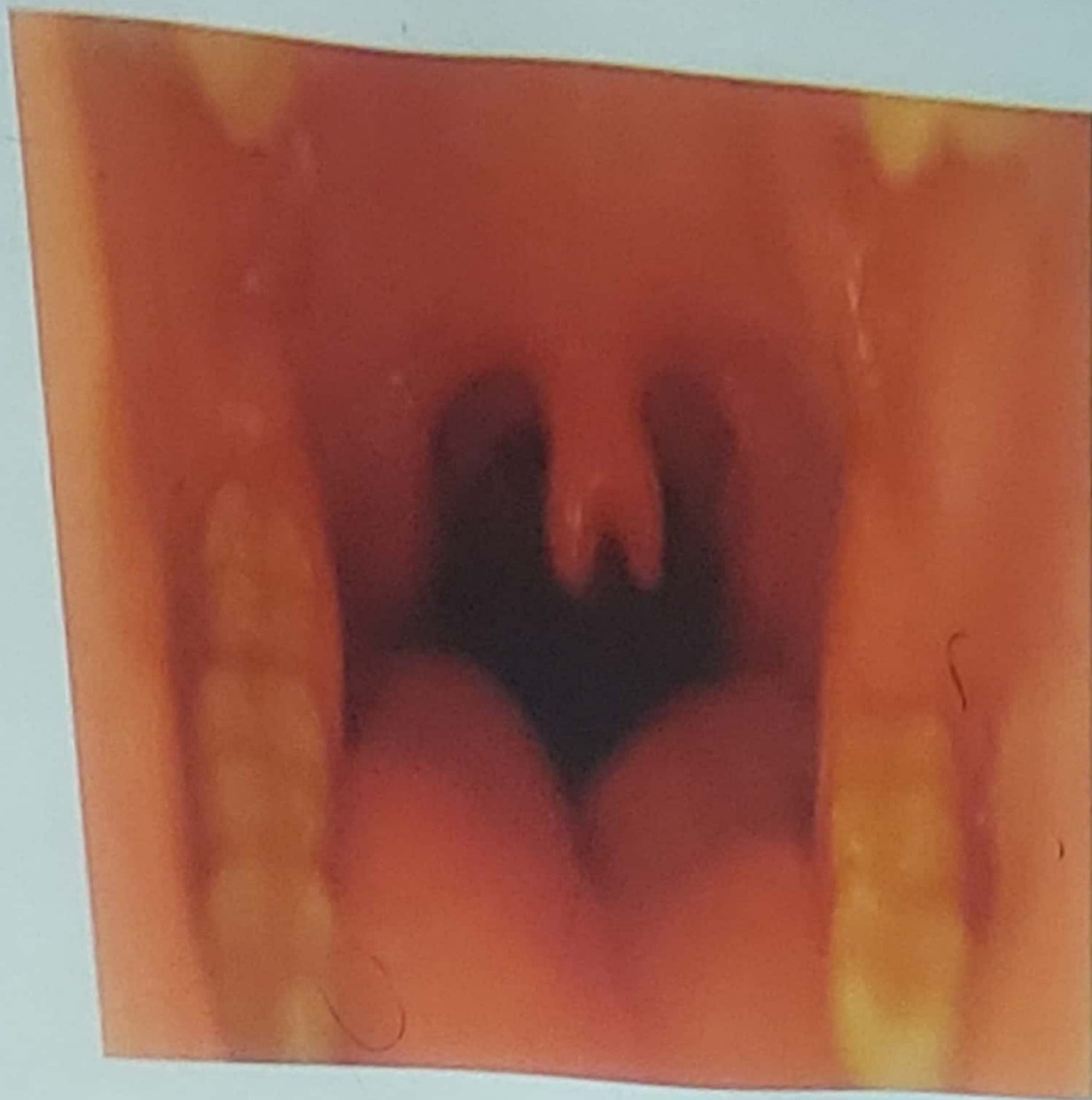

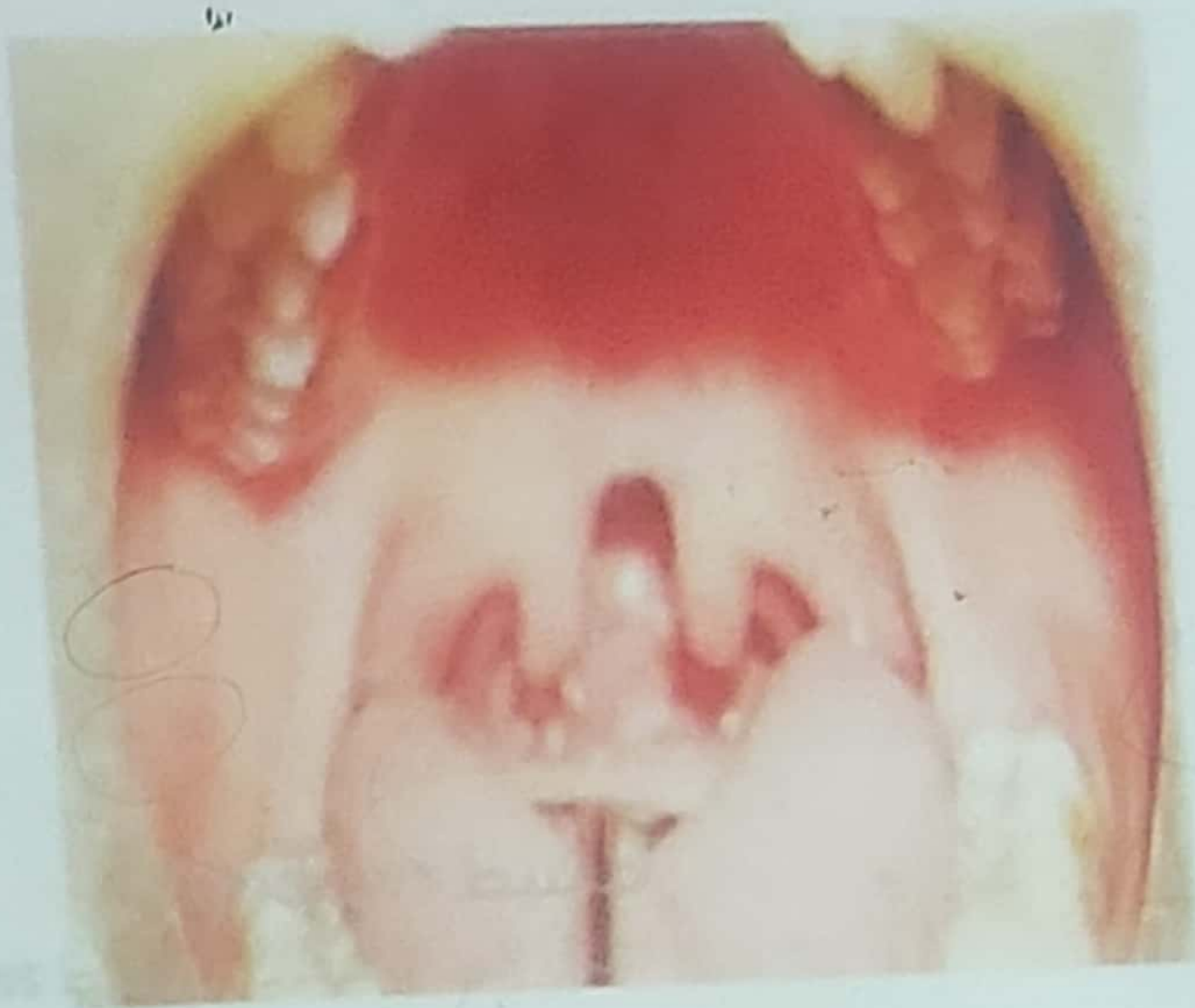

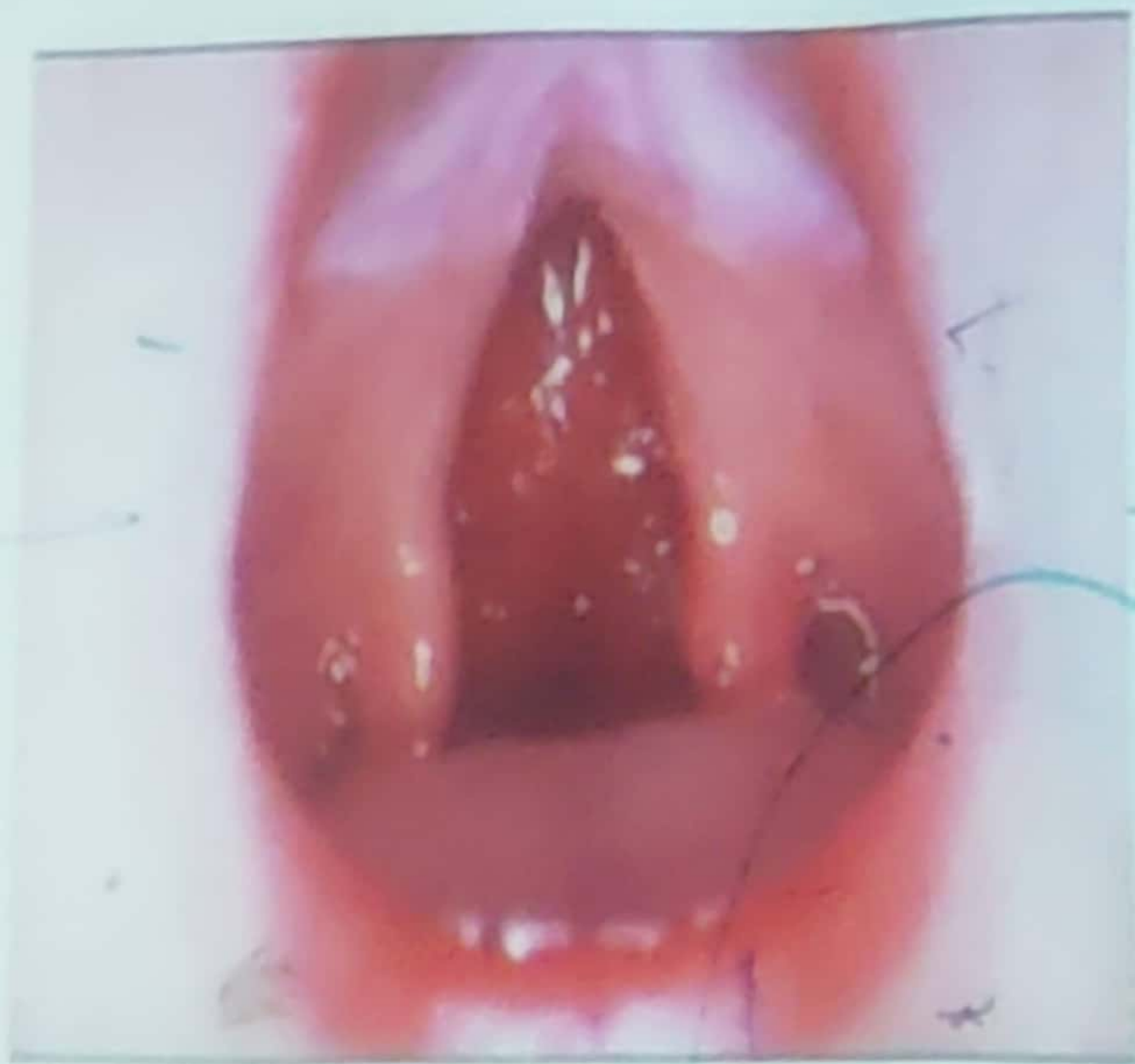

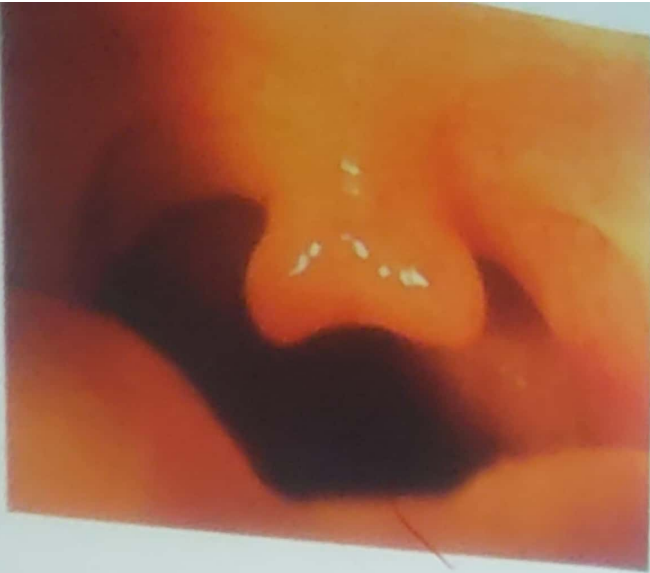

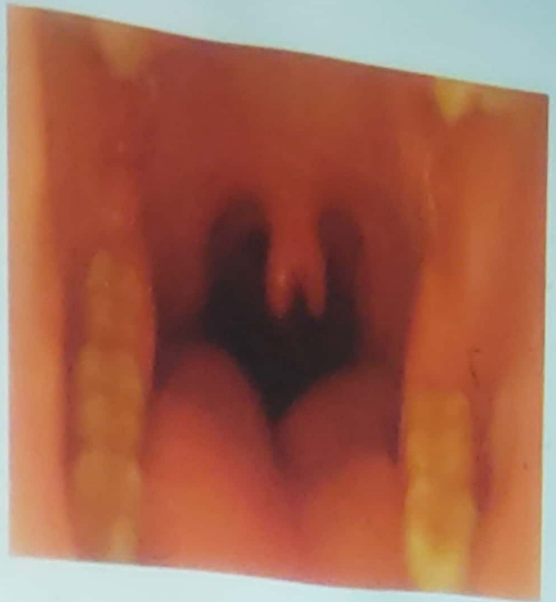

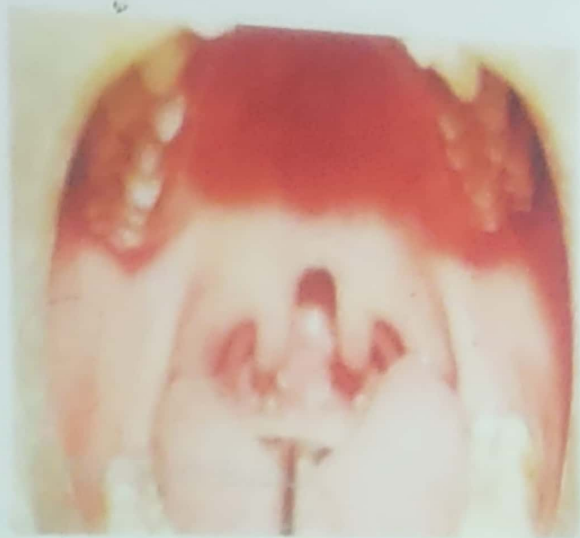

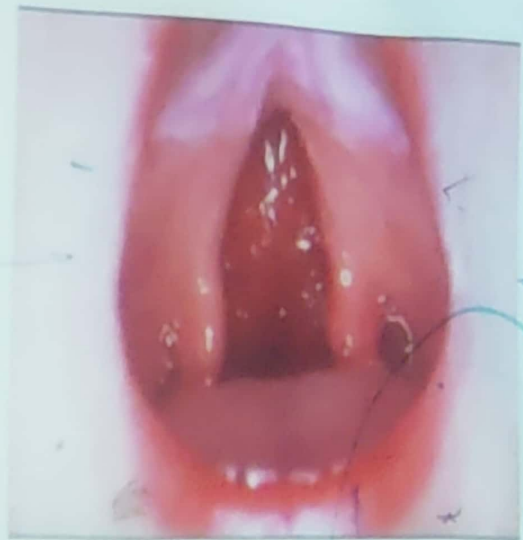

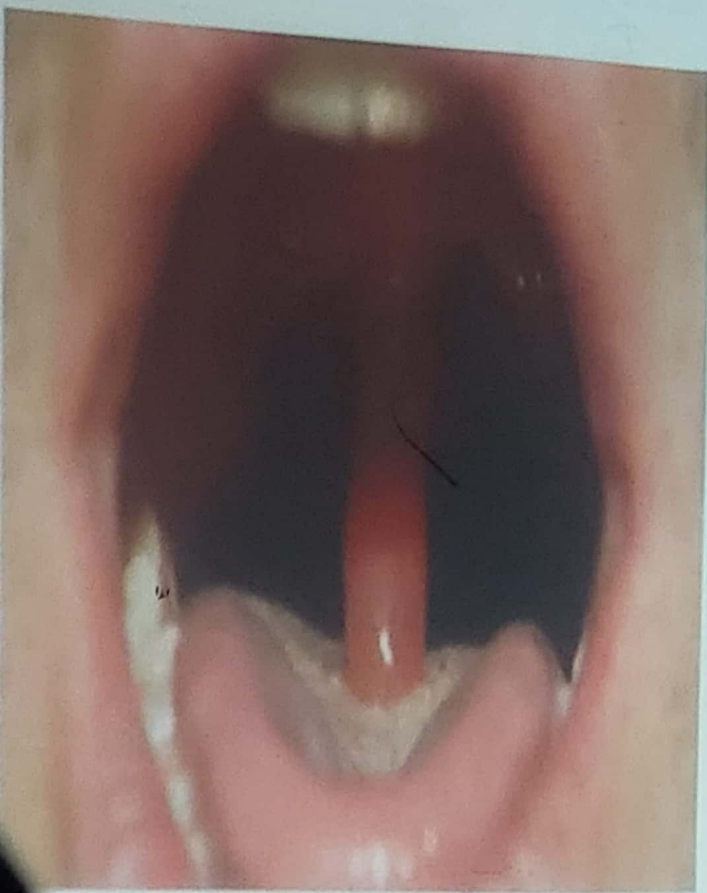

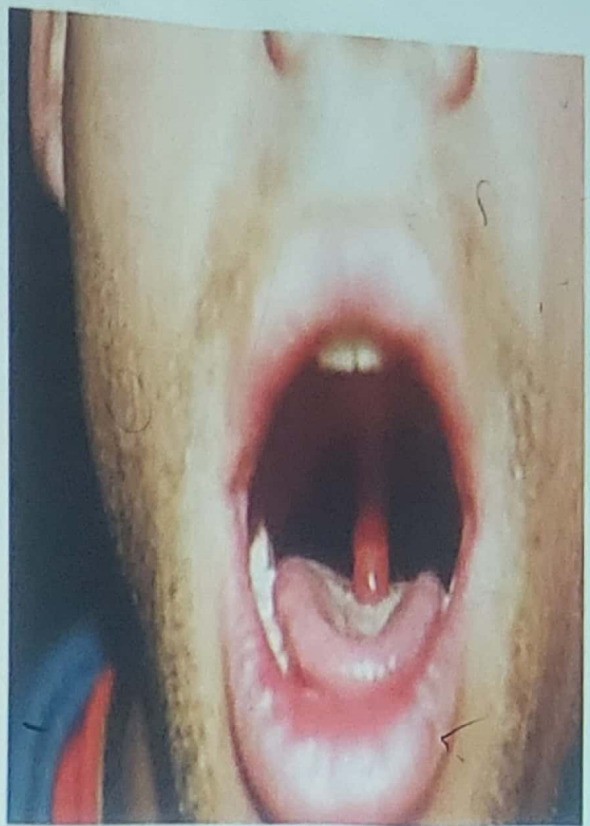

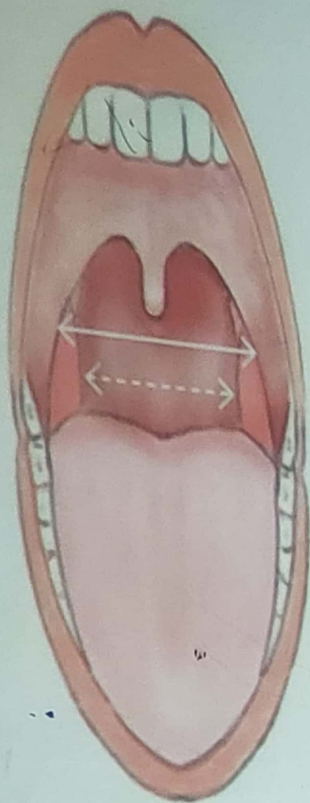

Stage I
($<25\%$)



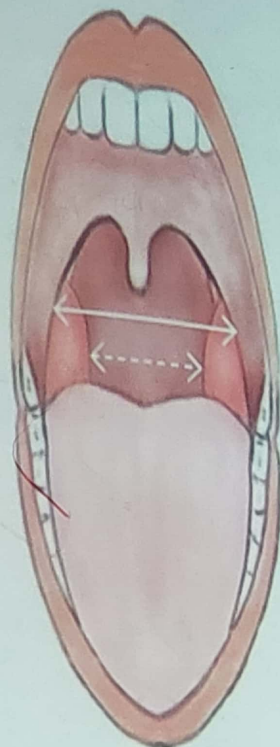

Stage II
($>25\% <50\%$)



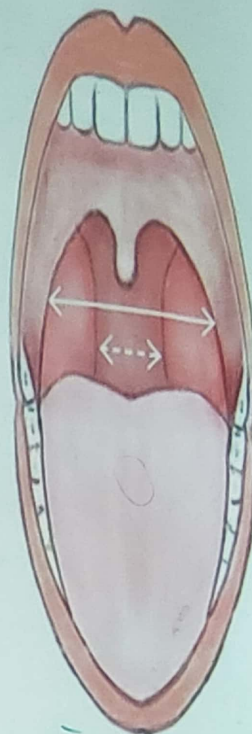

Stage III
($>50\% <75\%$)



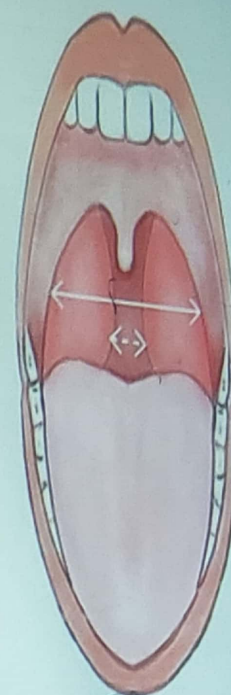

Stage IV
($>75\%$)



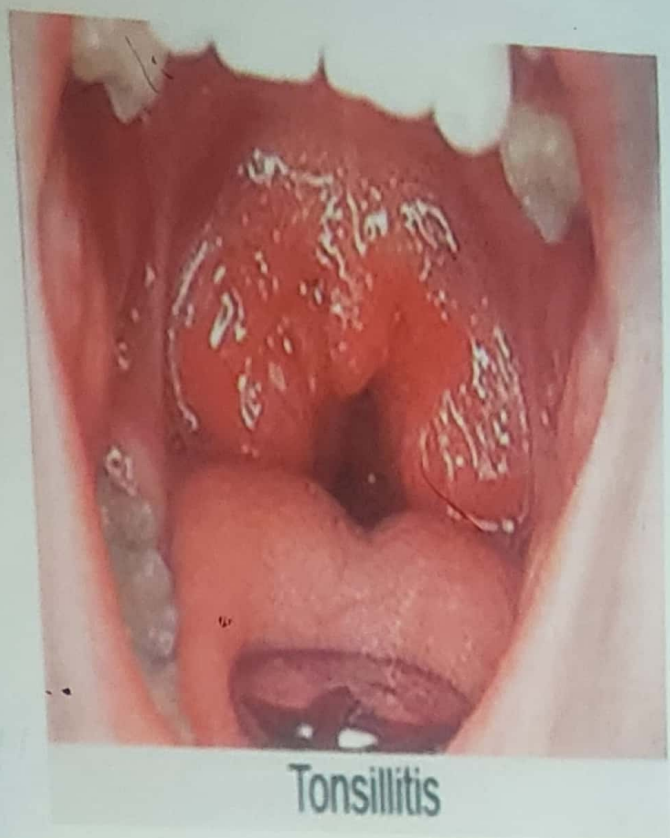

Tonsillitis



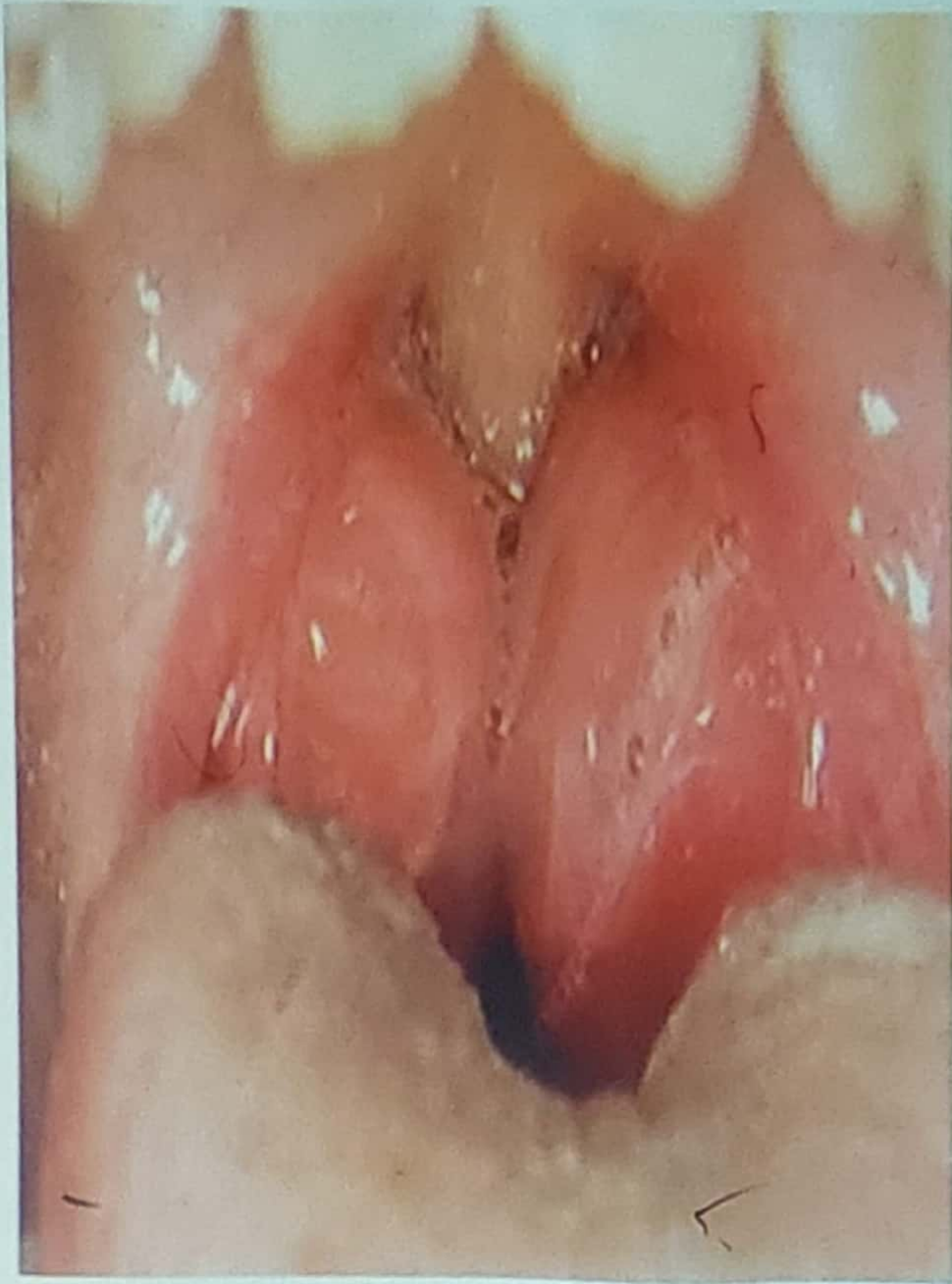

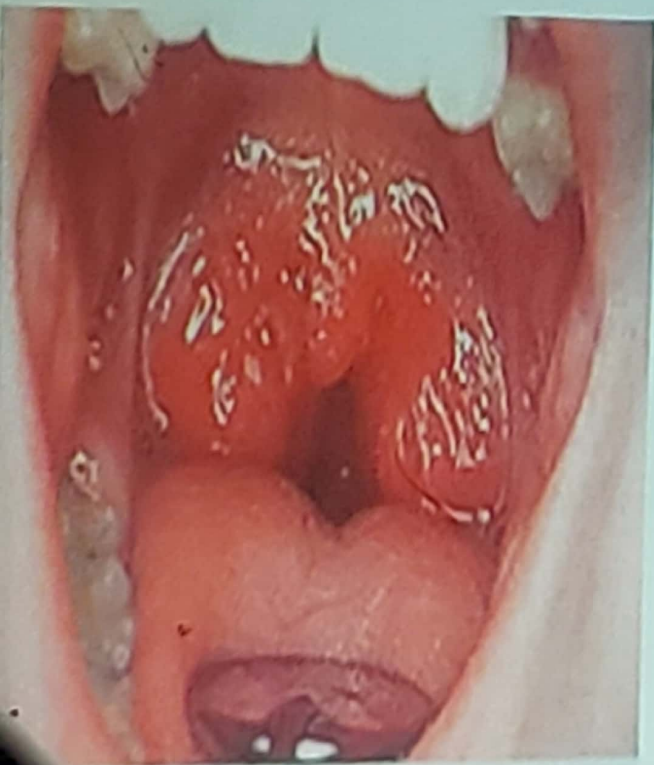

Tonsillitis

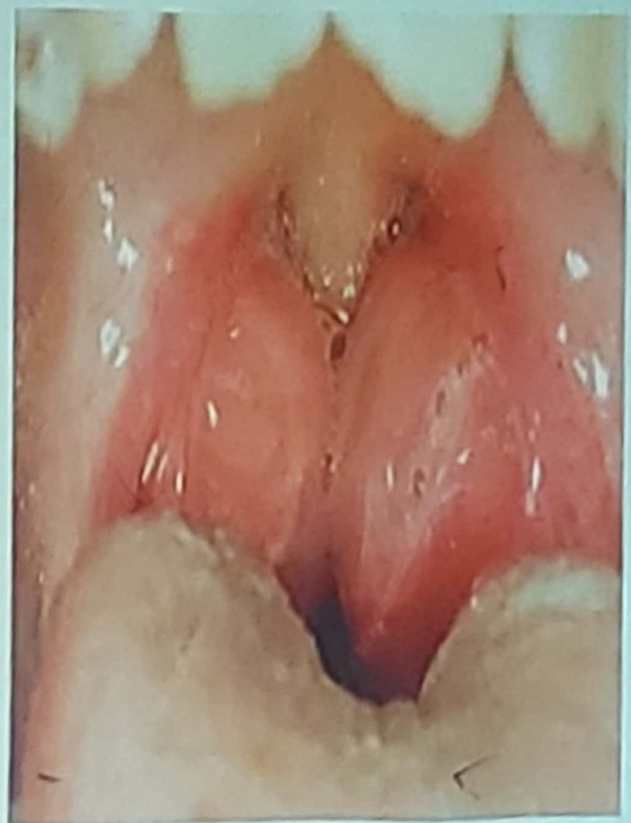

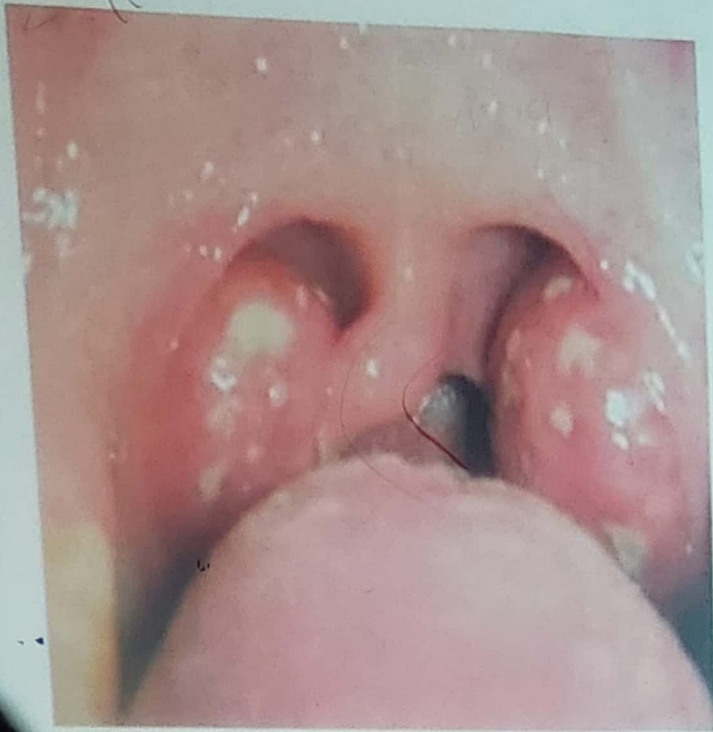

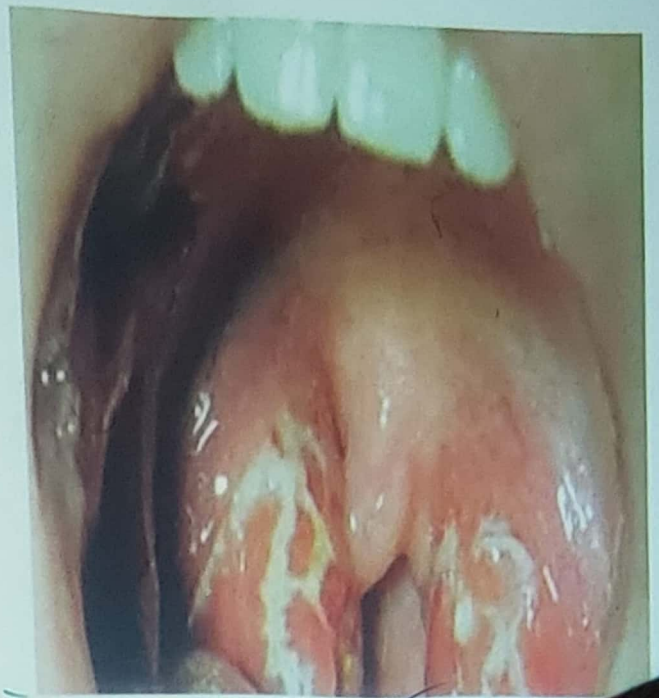

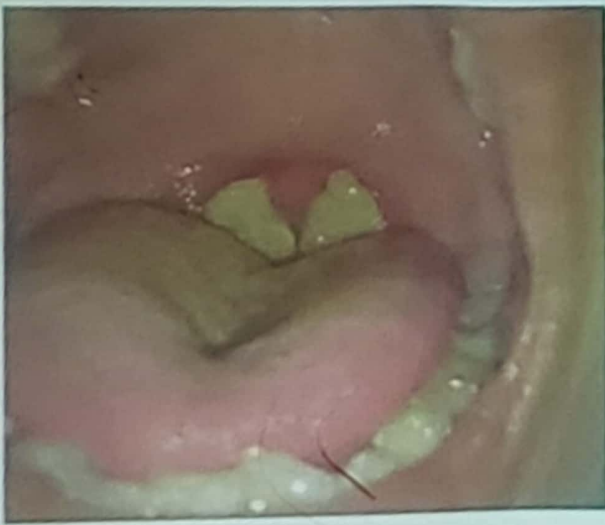

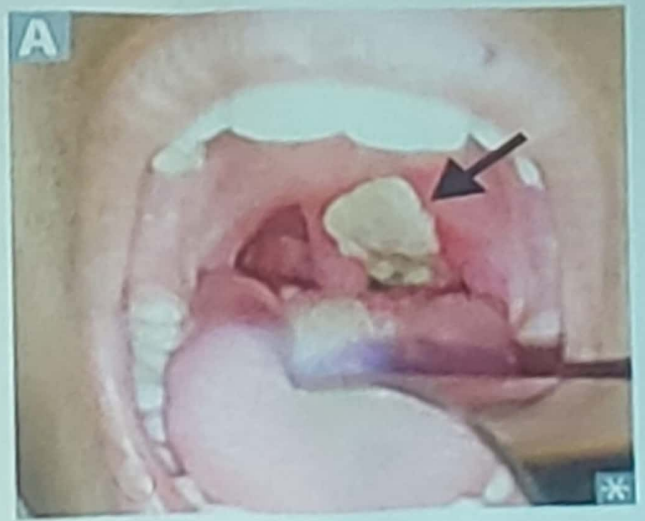

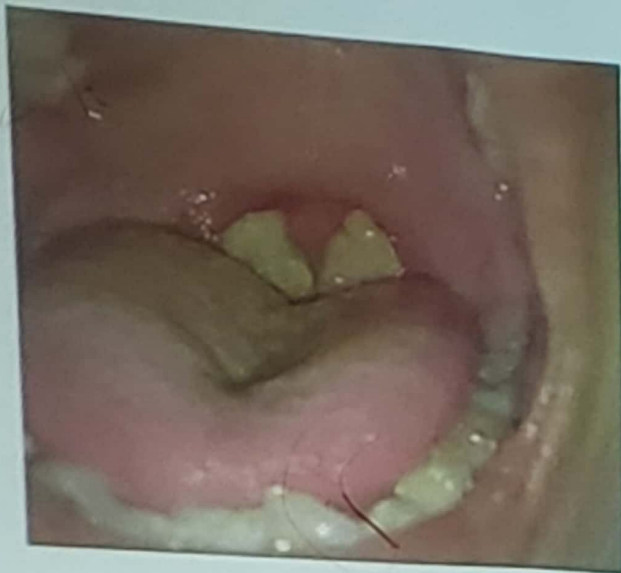

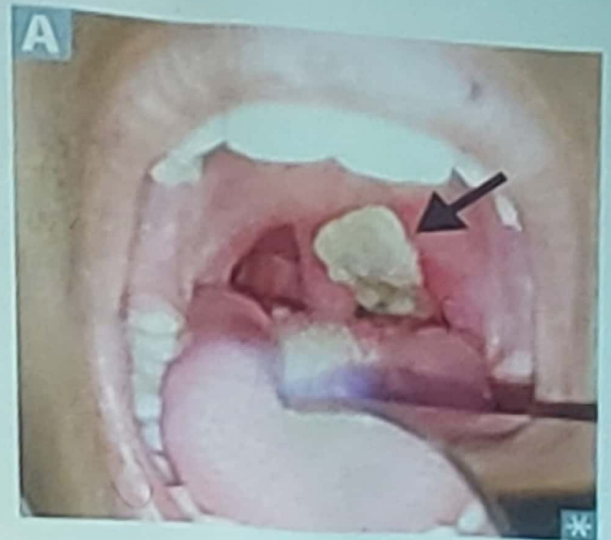

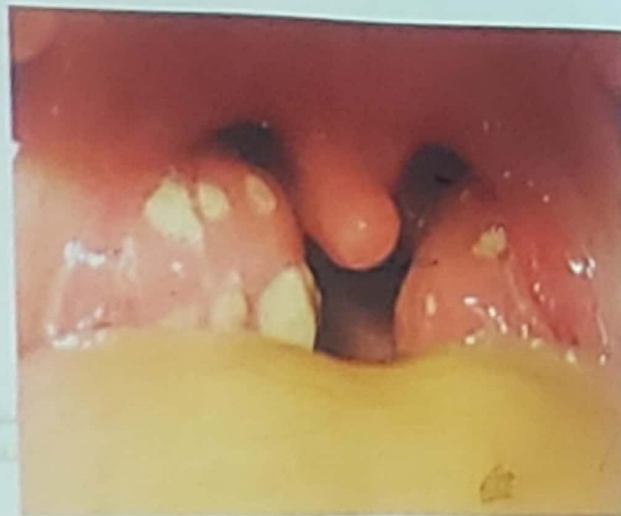

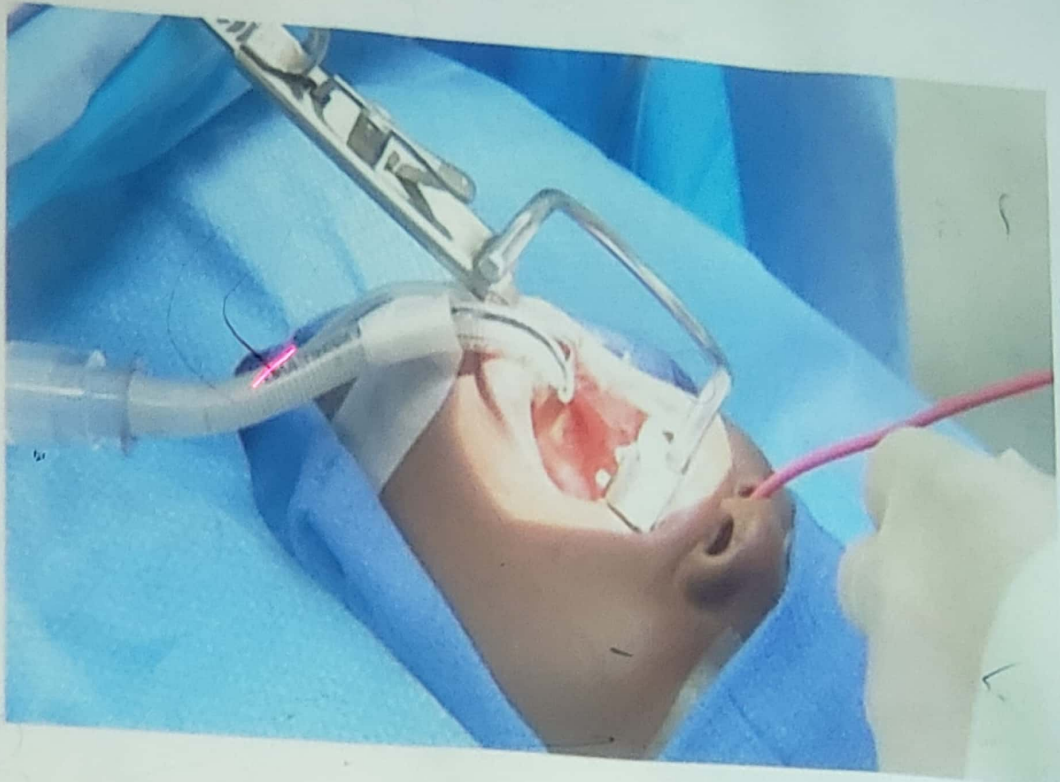

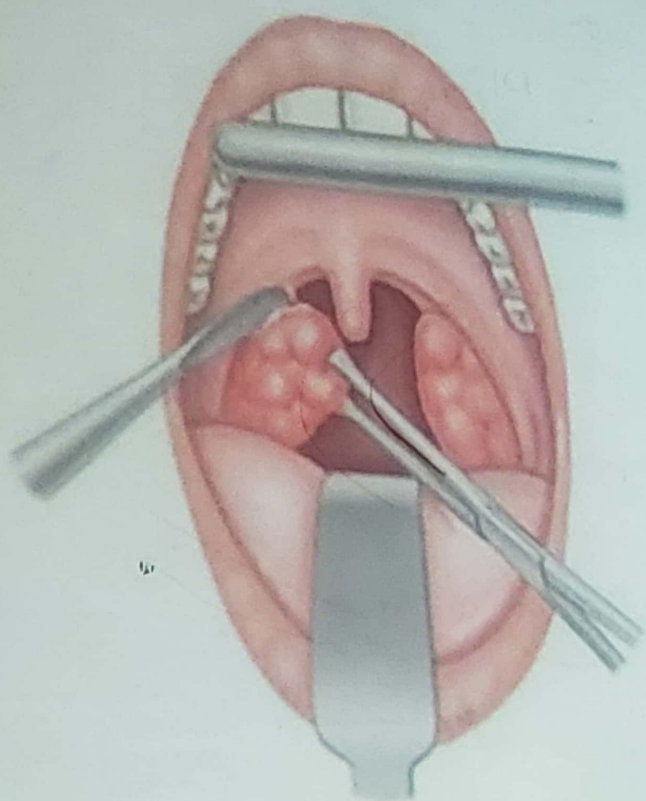

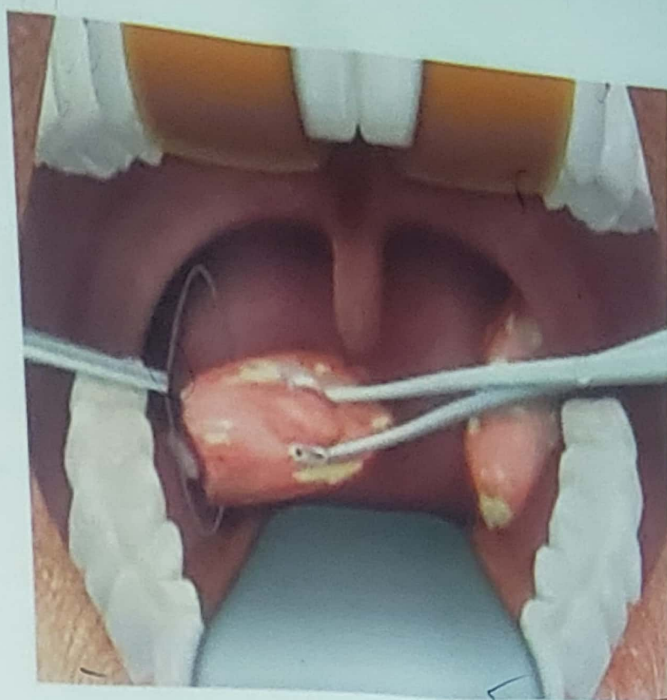

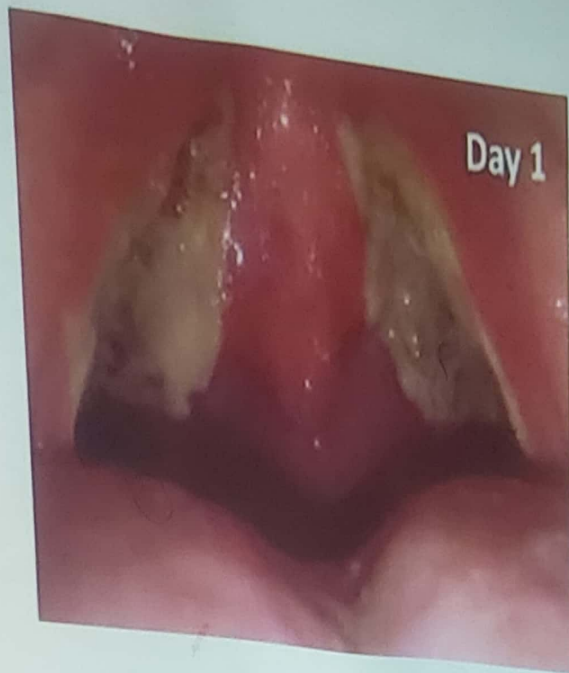

8

للطب Window
نظام التشغيل للكمبيوتر

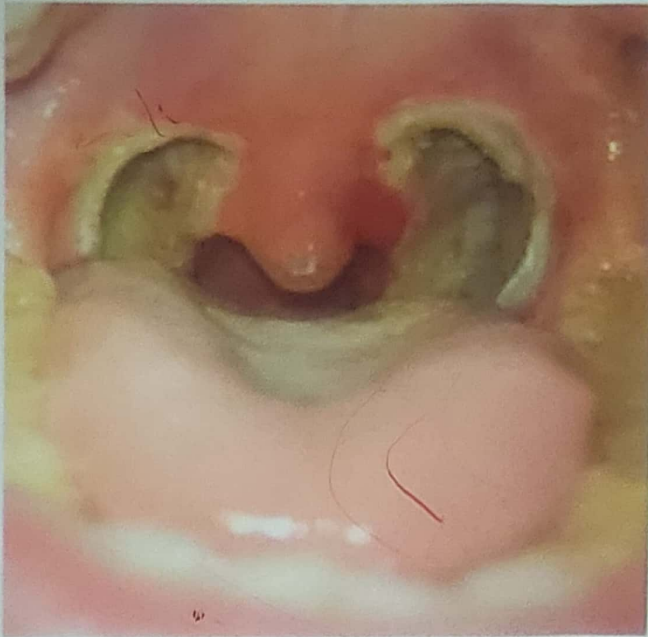

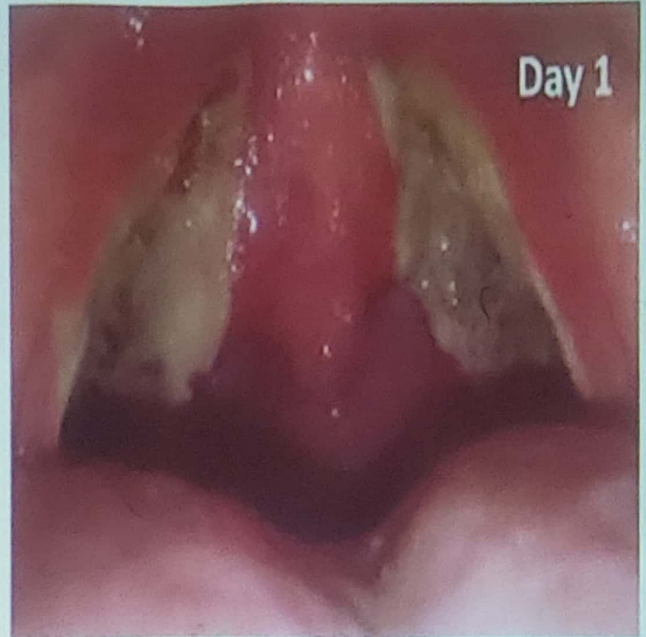

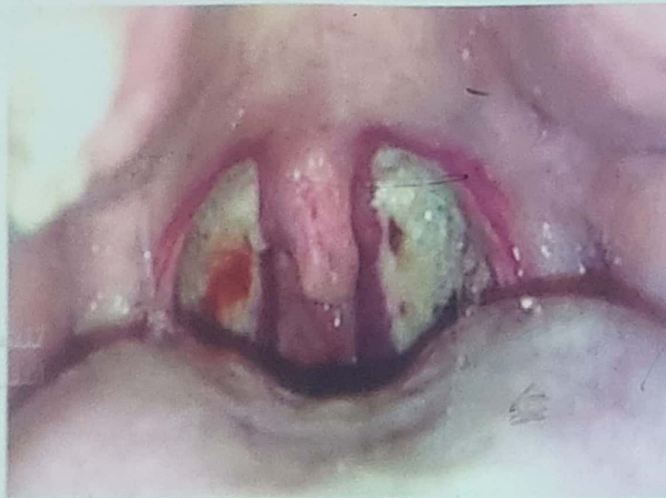

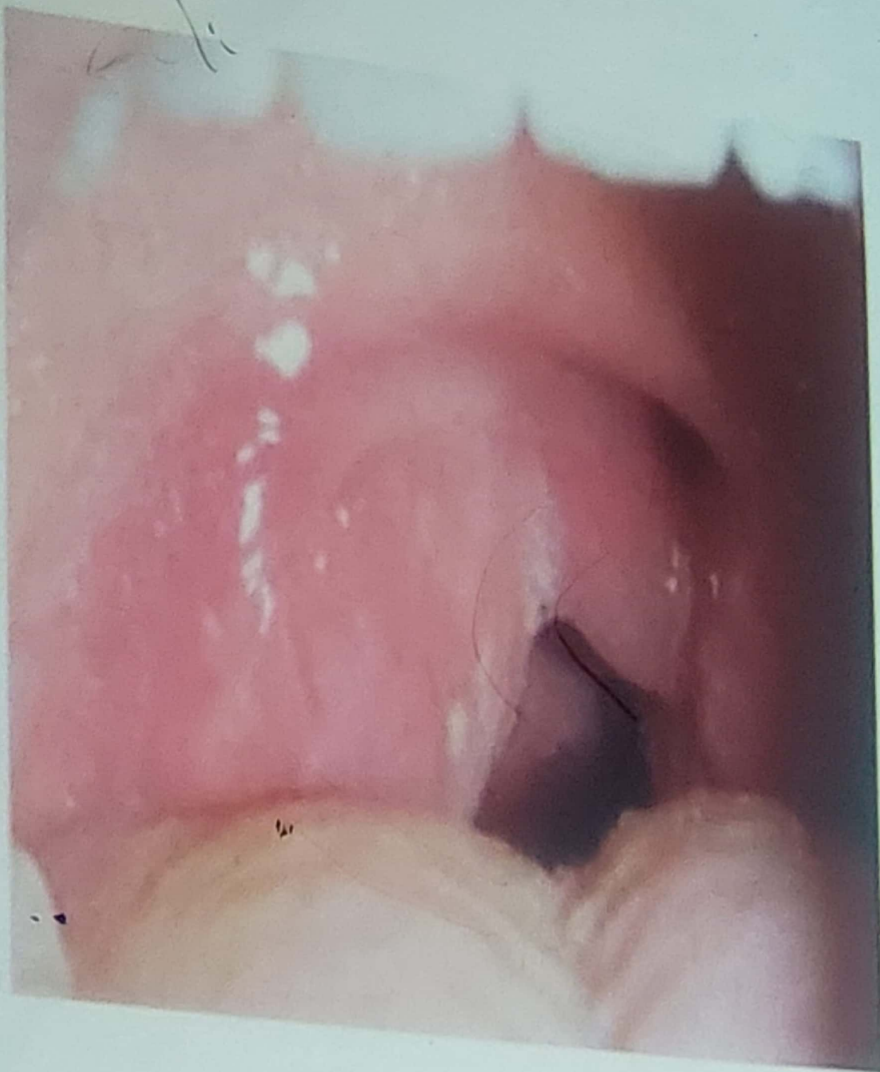

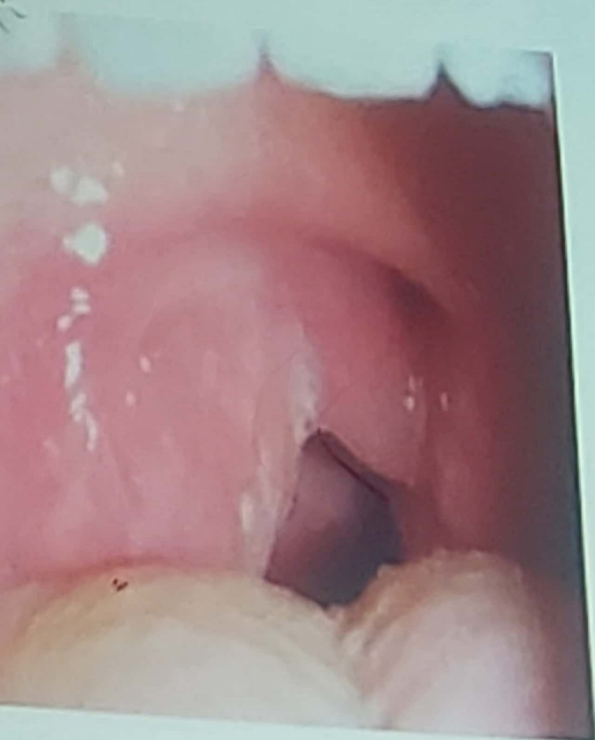

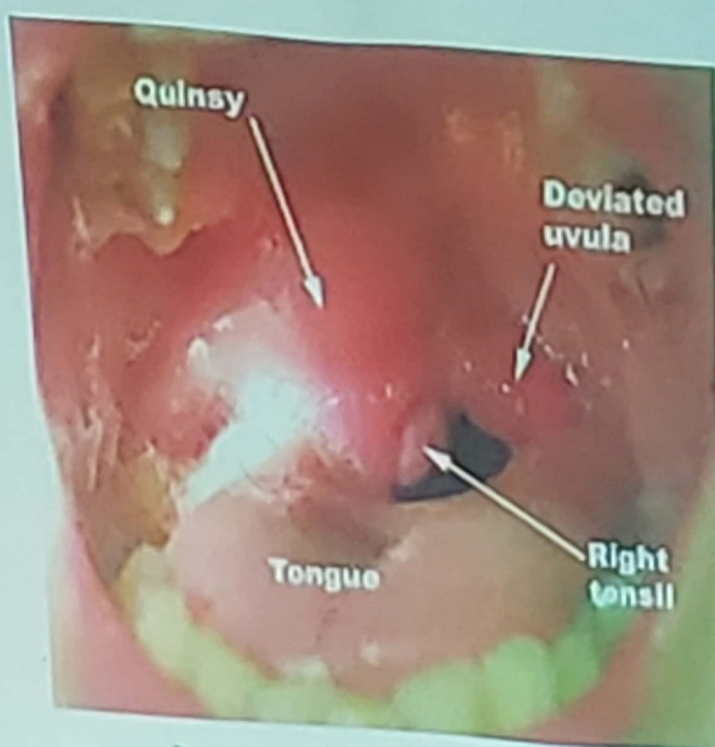

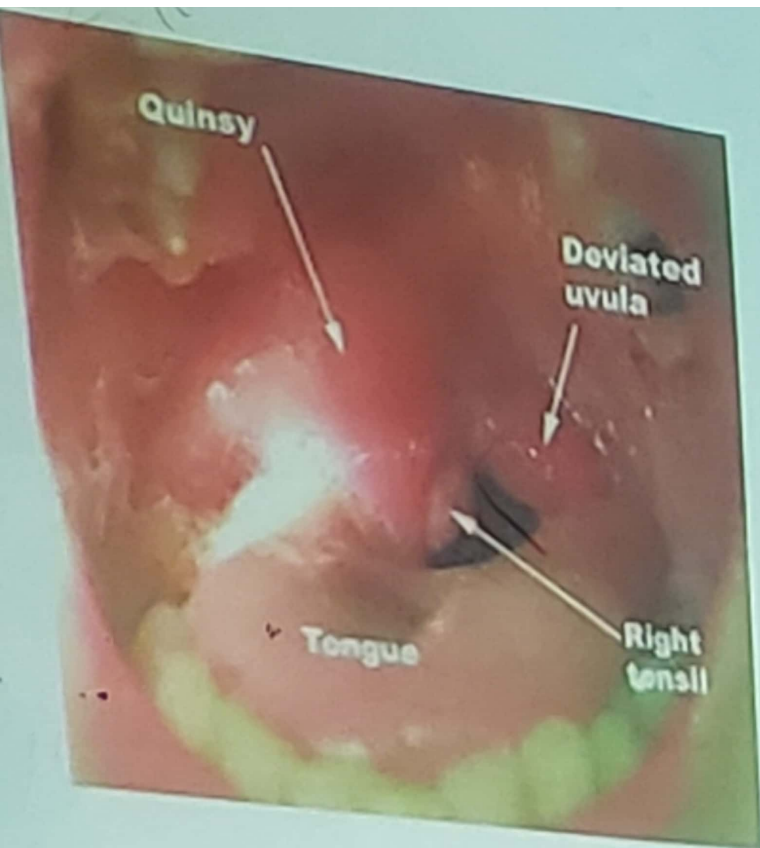

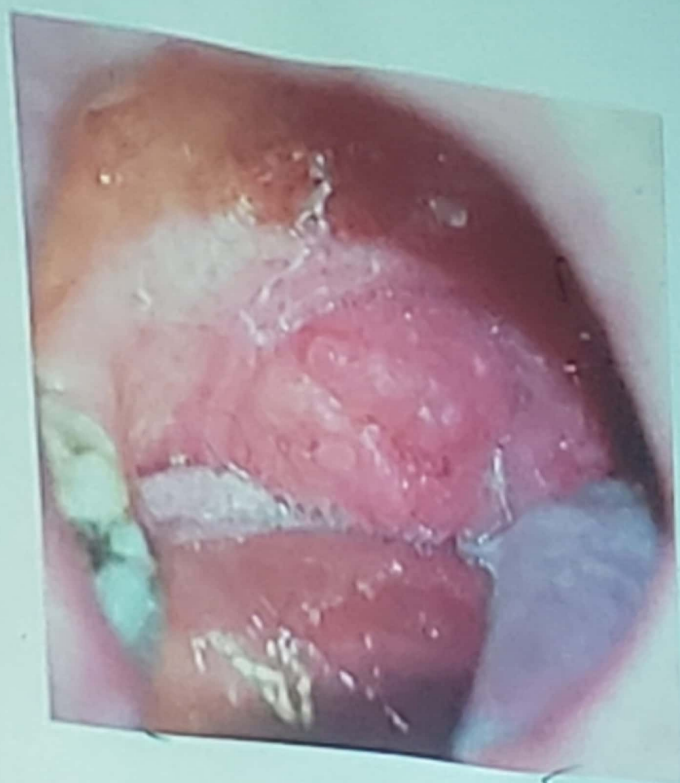

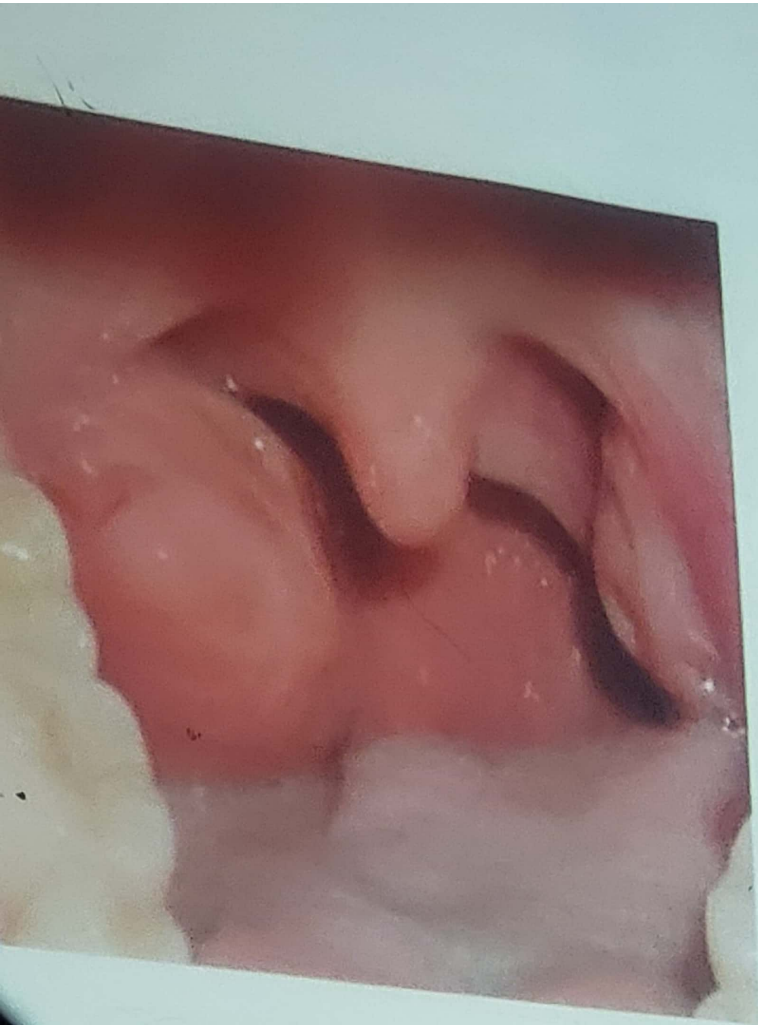

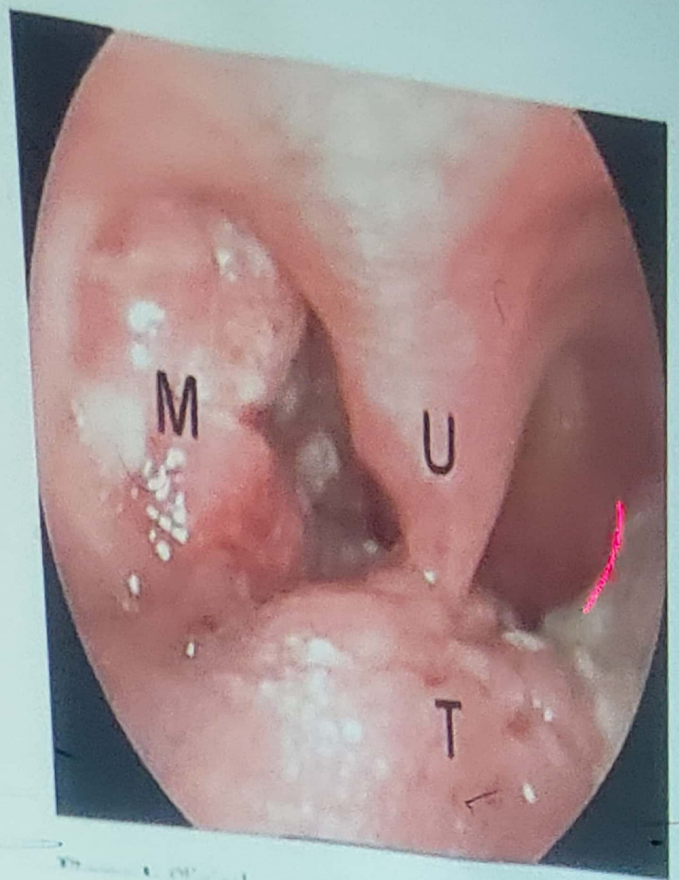

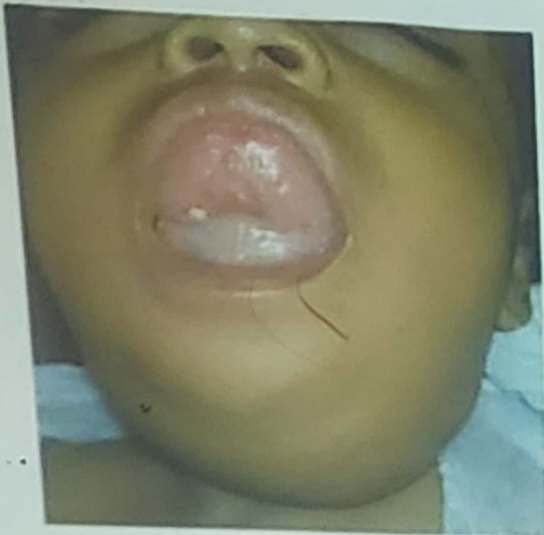

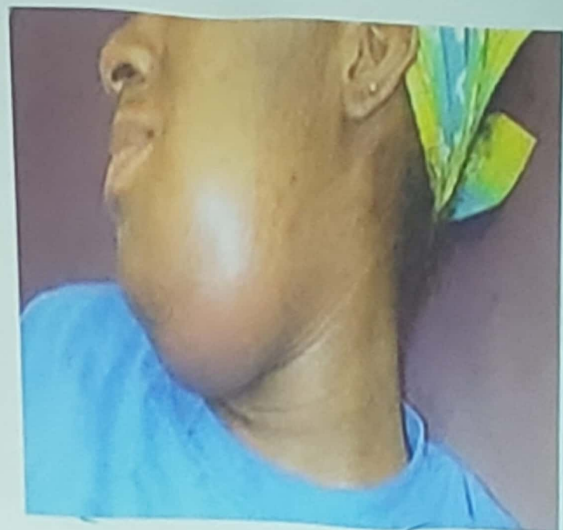

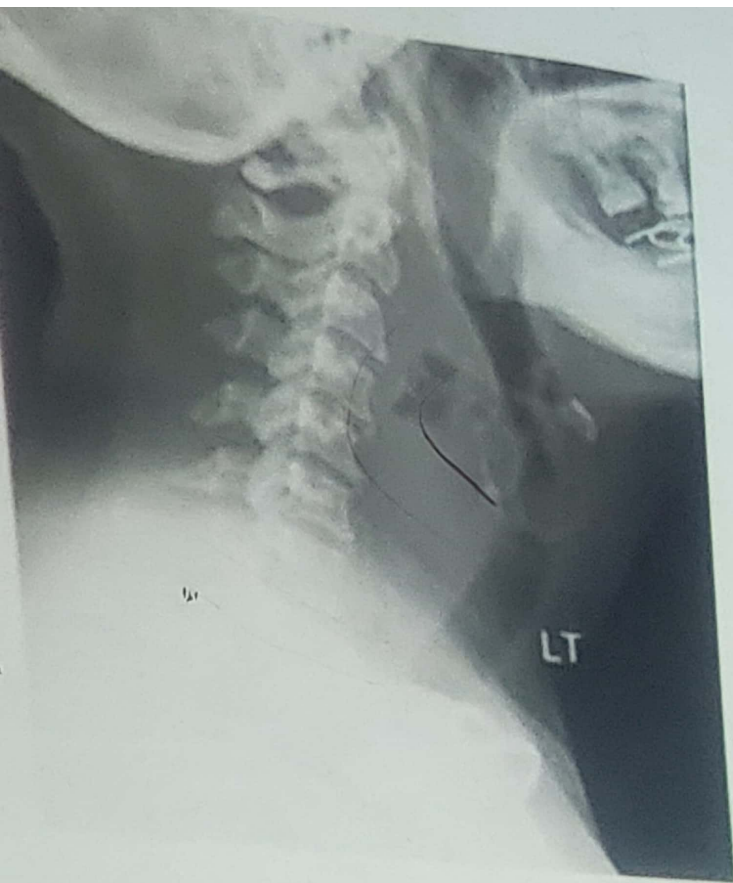

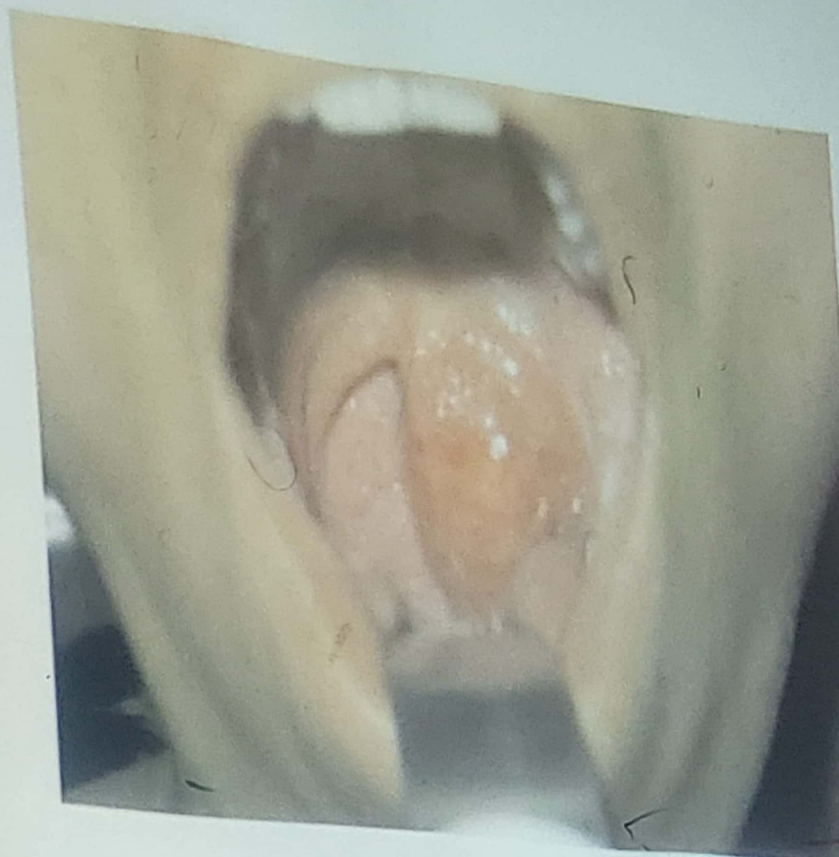

8
Window 2
Window 1

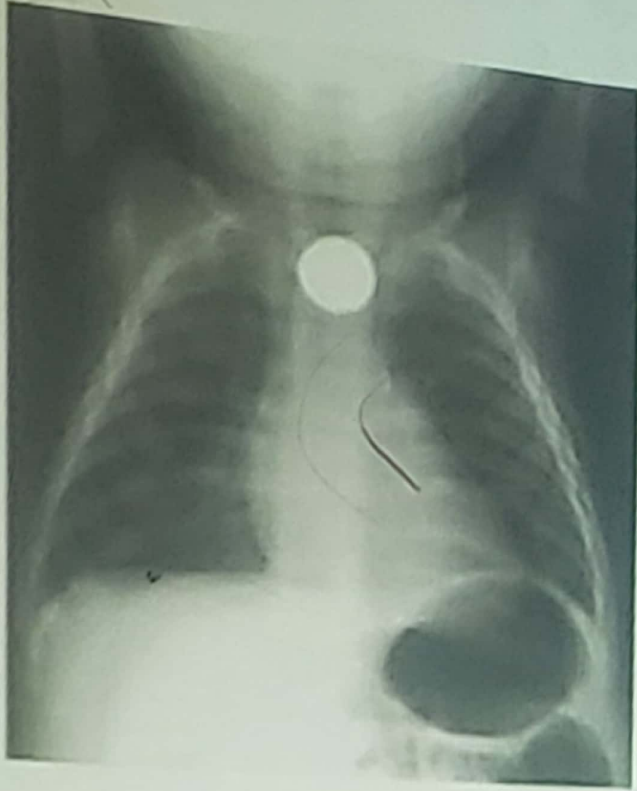

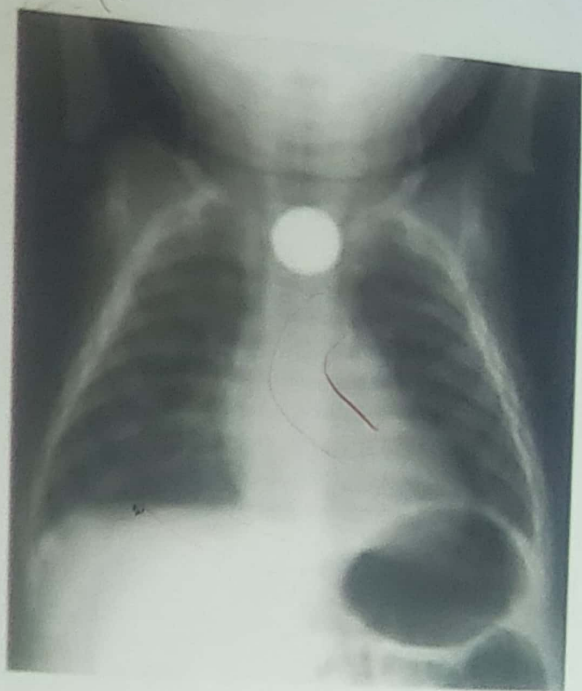

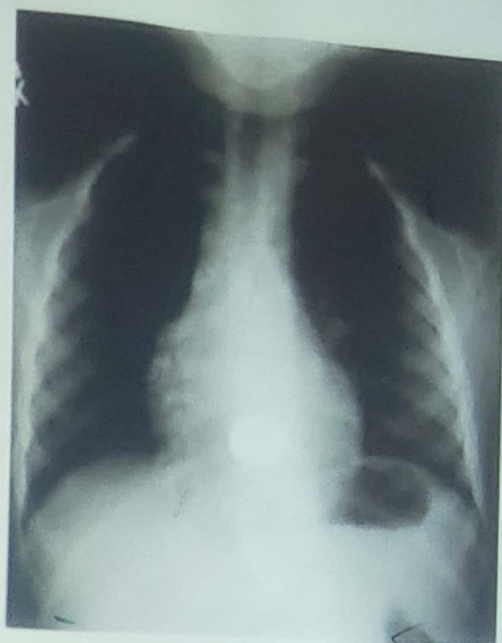

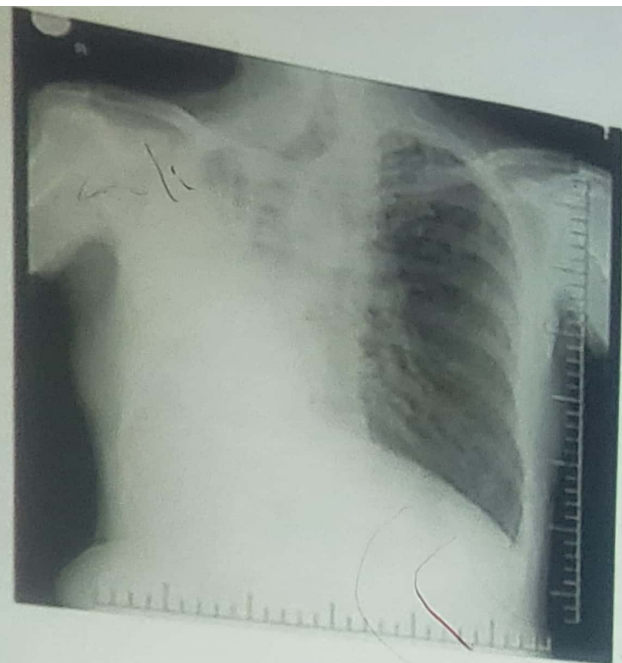

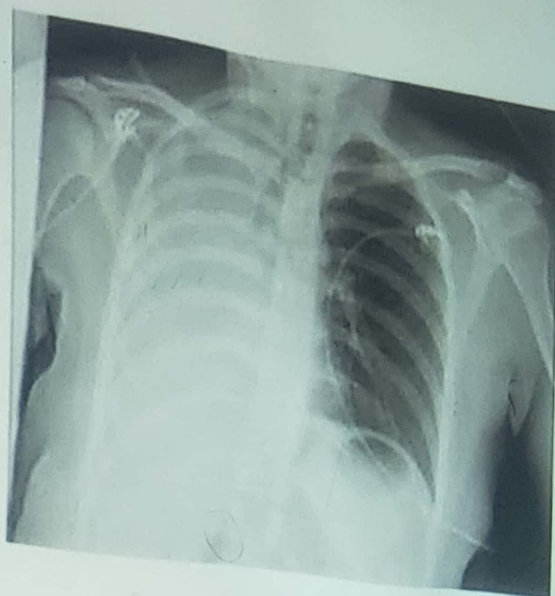

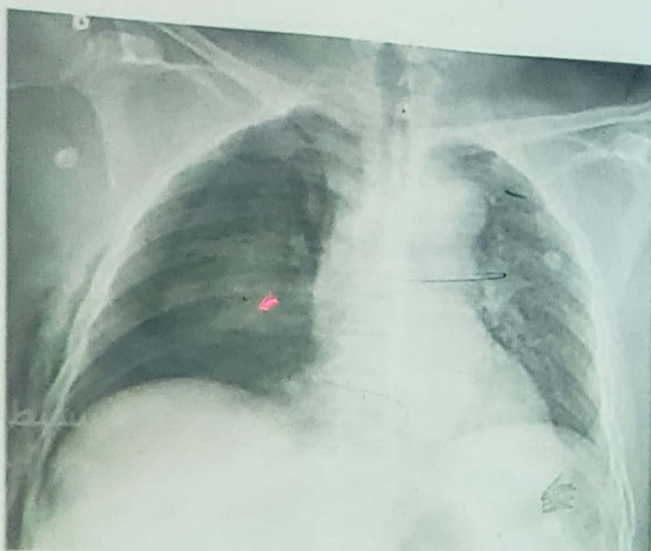

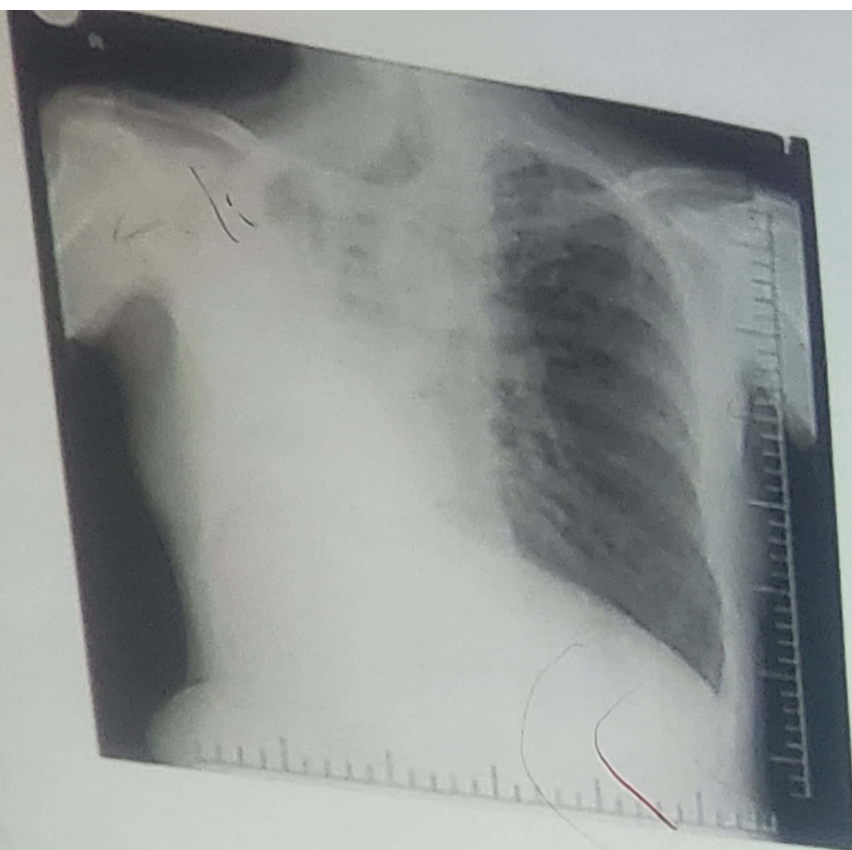

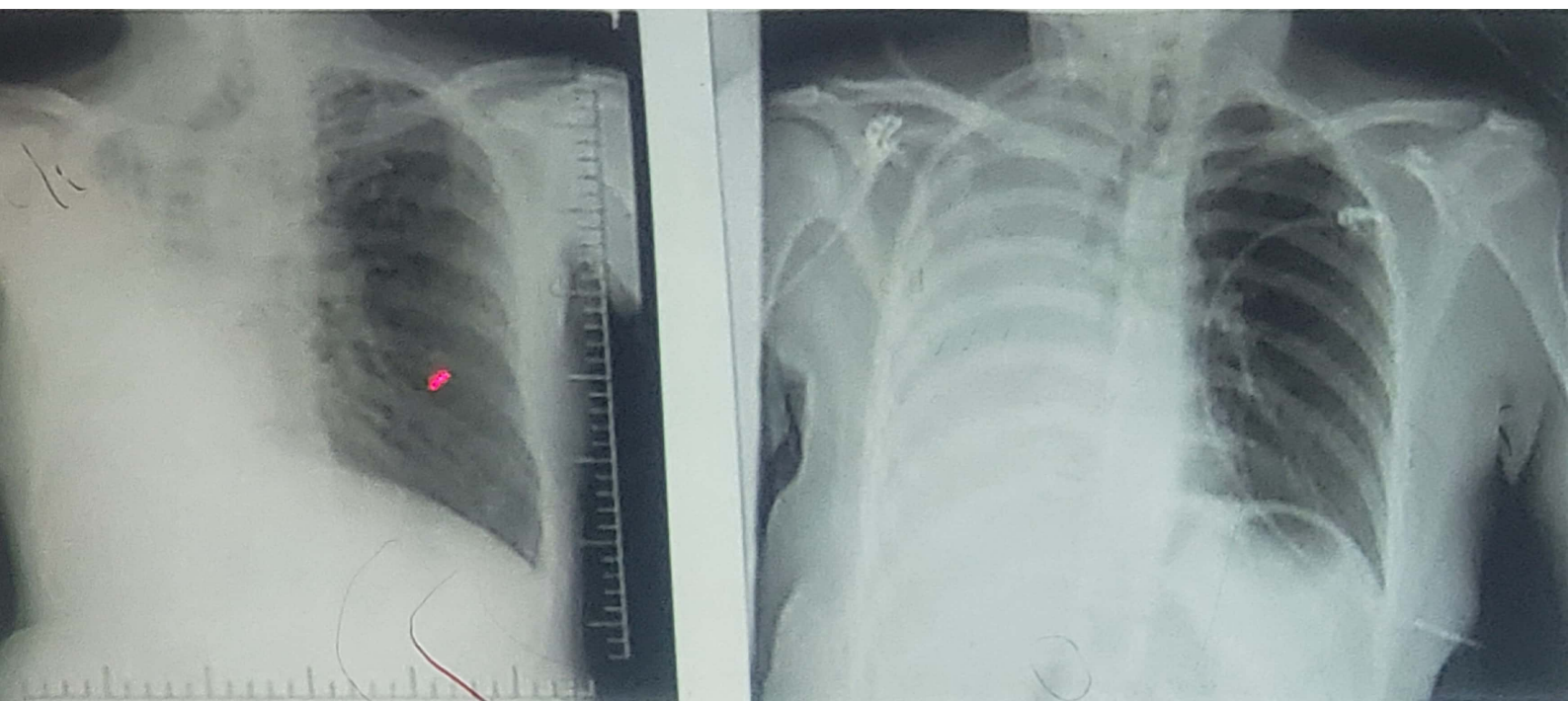

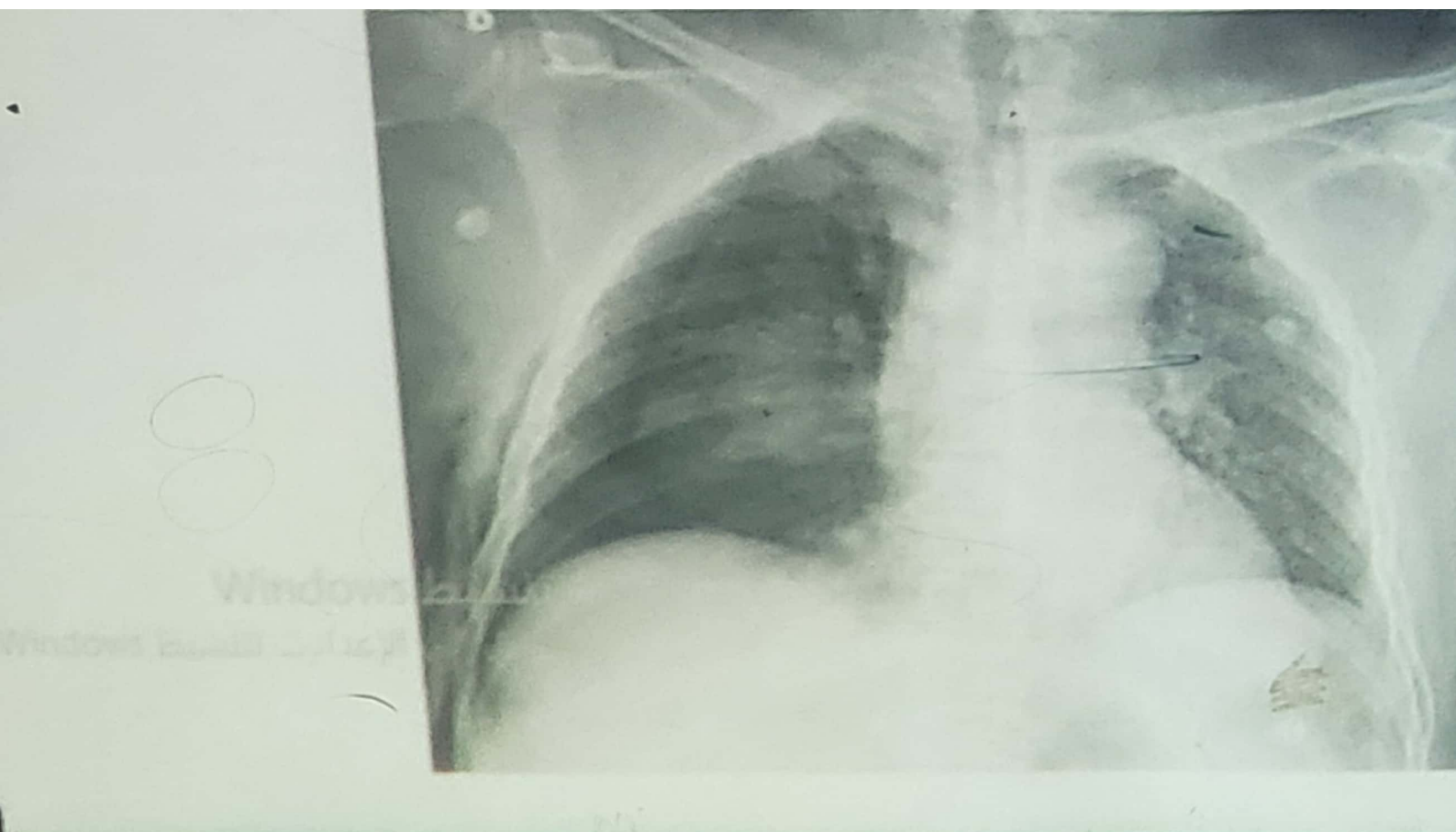

Ash Forceps



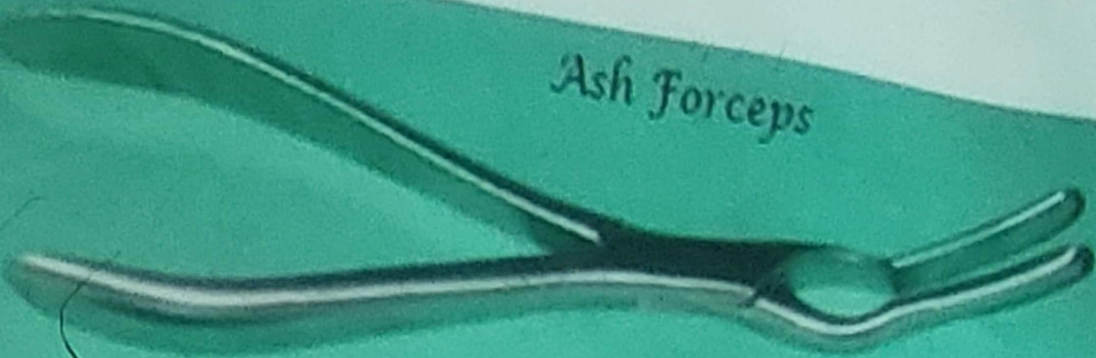

Walsham forceps

